



**Julie presented at 48 years of age, complaining of her substantial midline diastema which had caused her much longstanding embarrassment.**



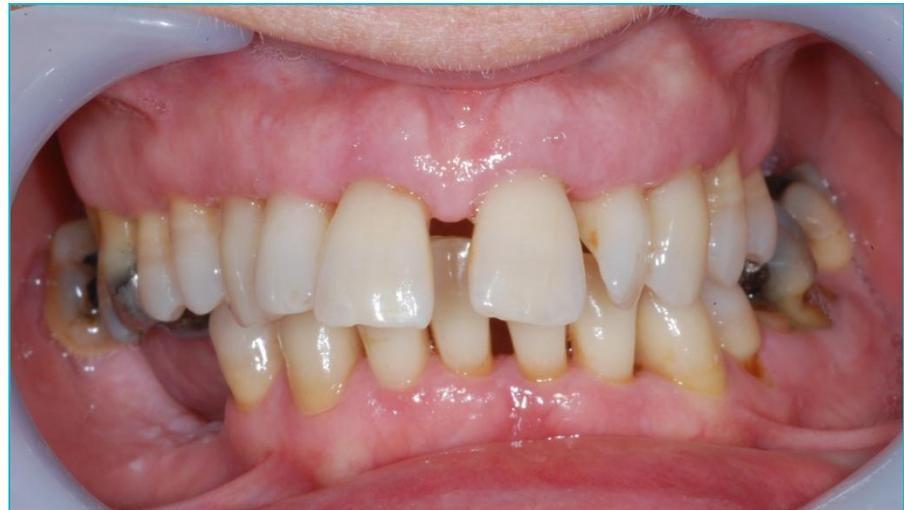

**An upper fixed brace of the aesthetic type (Spirit by Ormco) was used over a 14 month period to close the upper spacing and align the upper arch.**



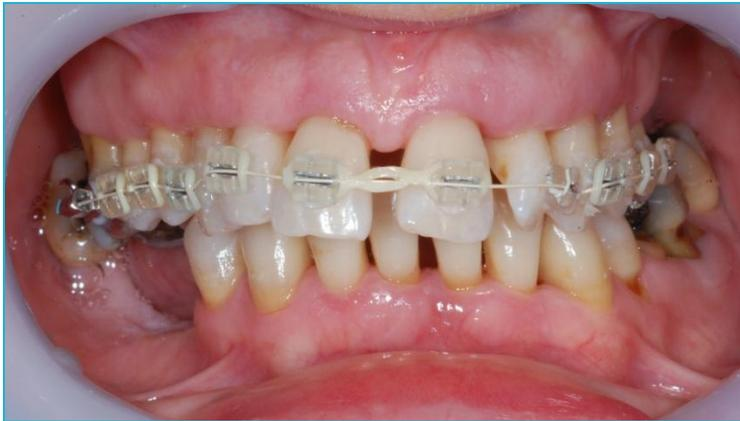

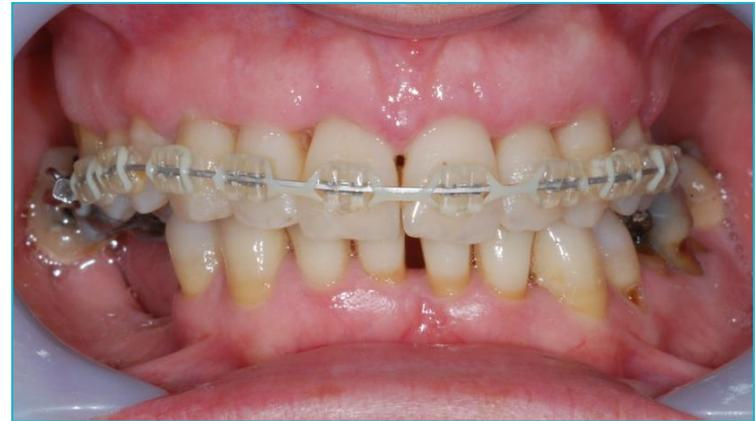

**Before**



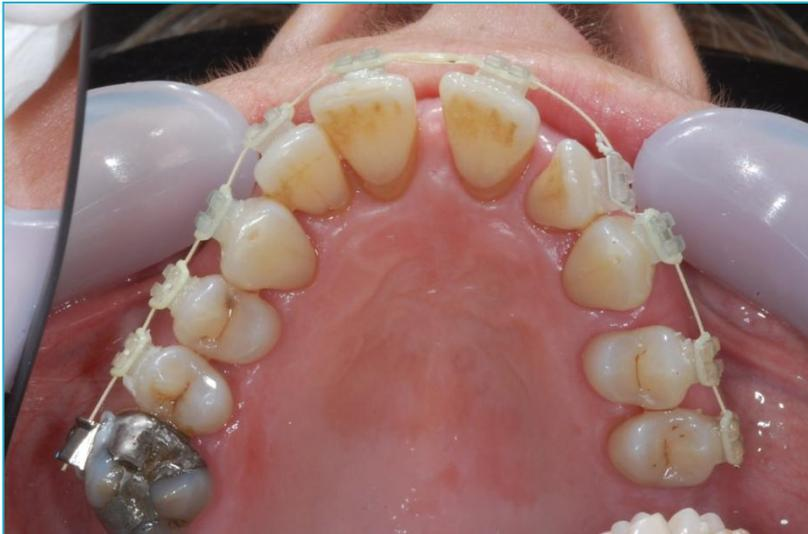

**After**





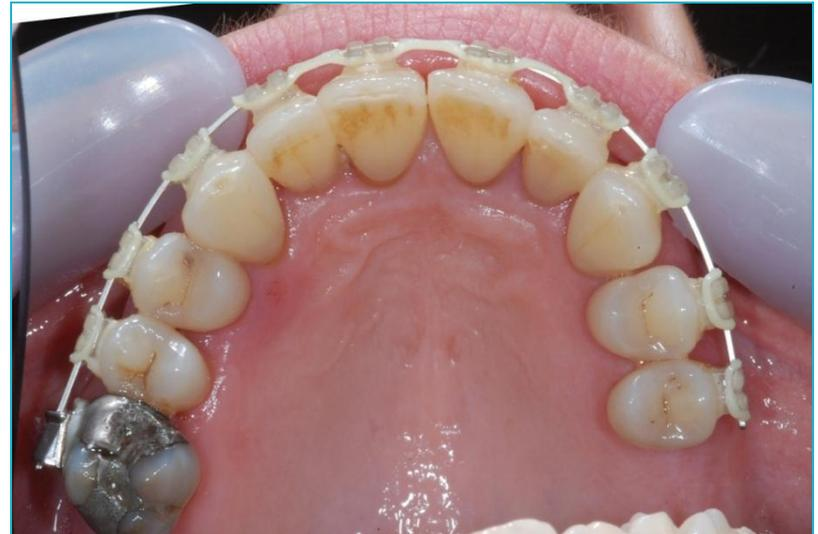

## The finished result



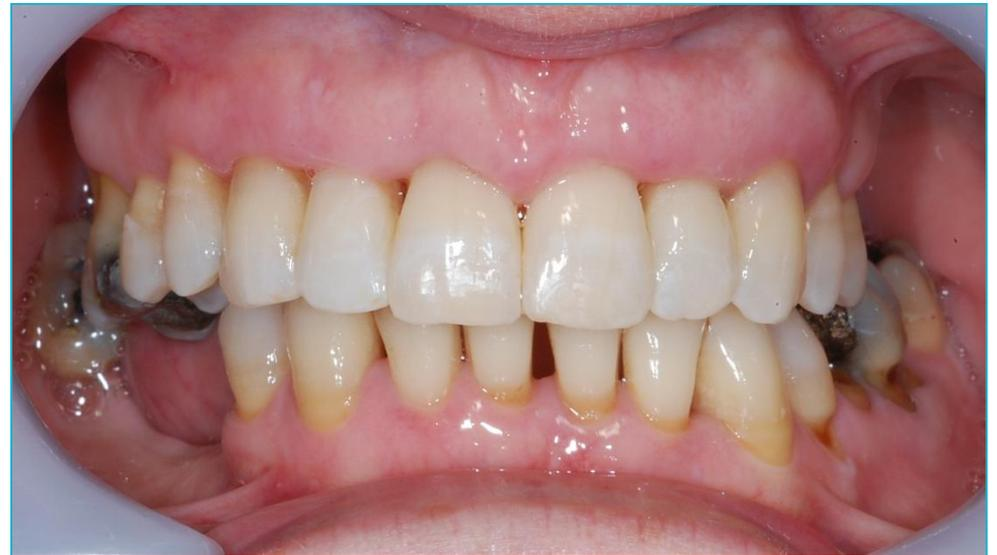

**Julie was delighted with the end result, which is retained with a fixed retainer.**

**Before**



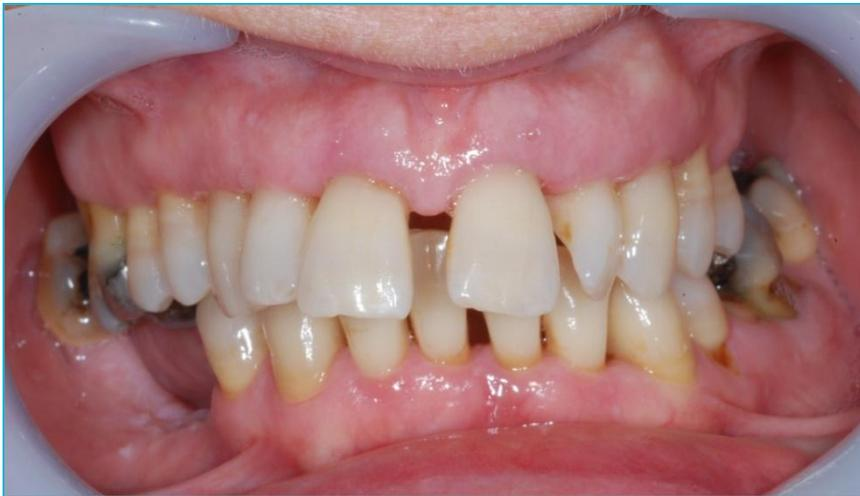

**After**



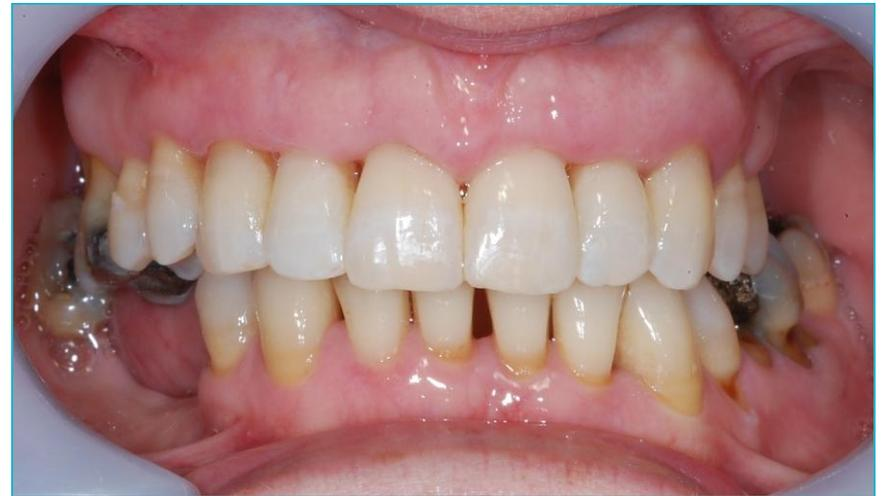

**Before**



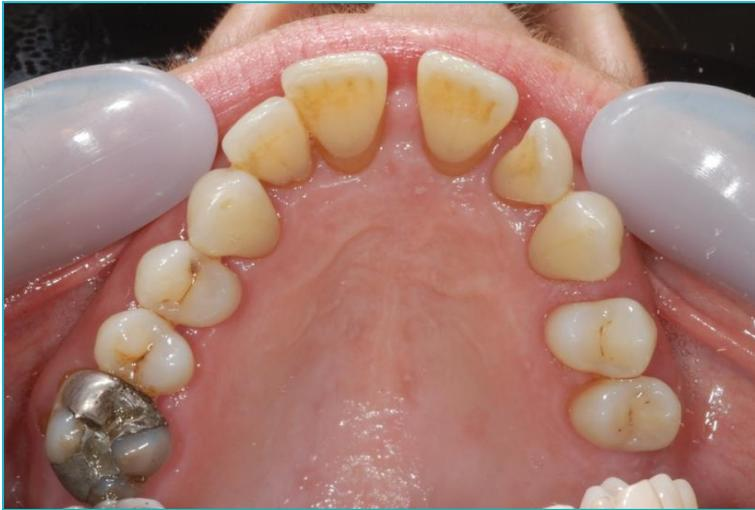

**After**



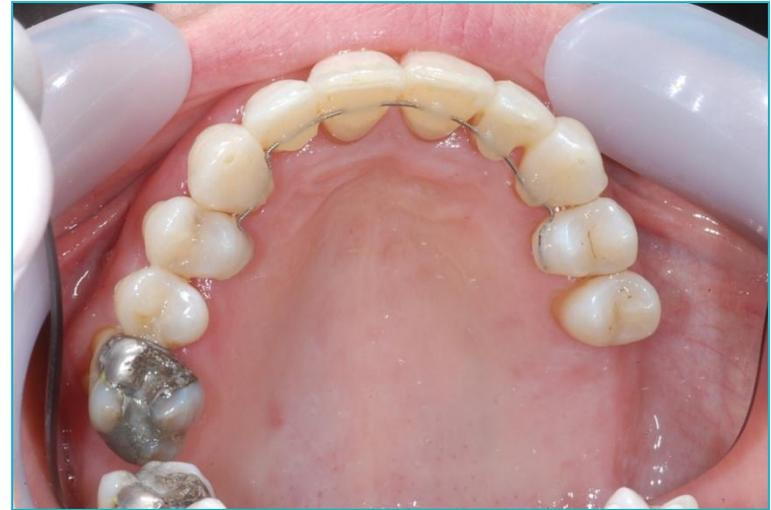

**Note the fixed retainer**

**Before**



**After**



# Smile Created By



*Confidence in your smile*