



*Confidence in your smile*

presents



In-Ovation<sup>®</sup> C



**Rebecca was concerned about the irregularity of her front teeth**



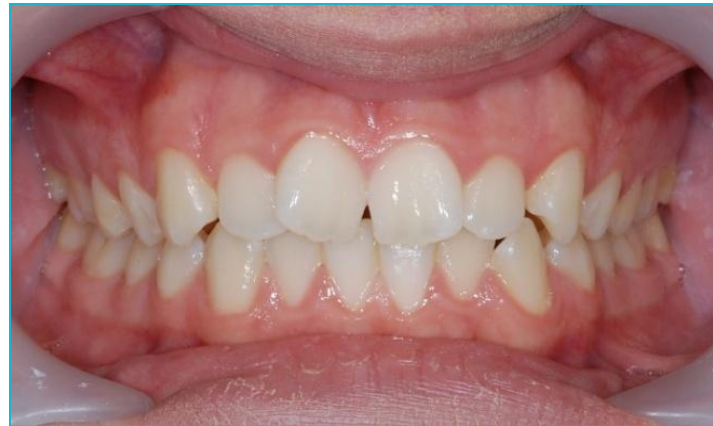

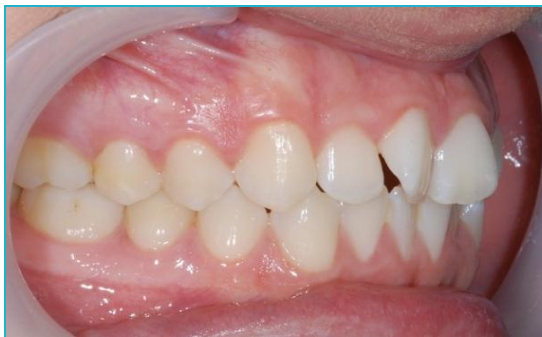

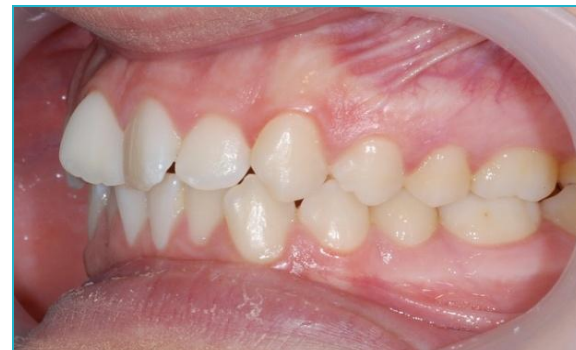

## Upper and Lower arches – before treatment



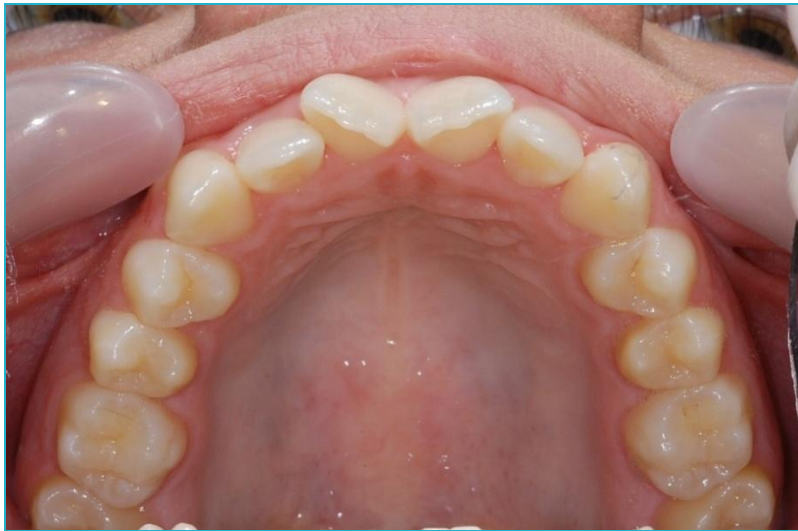

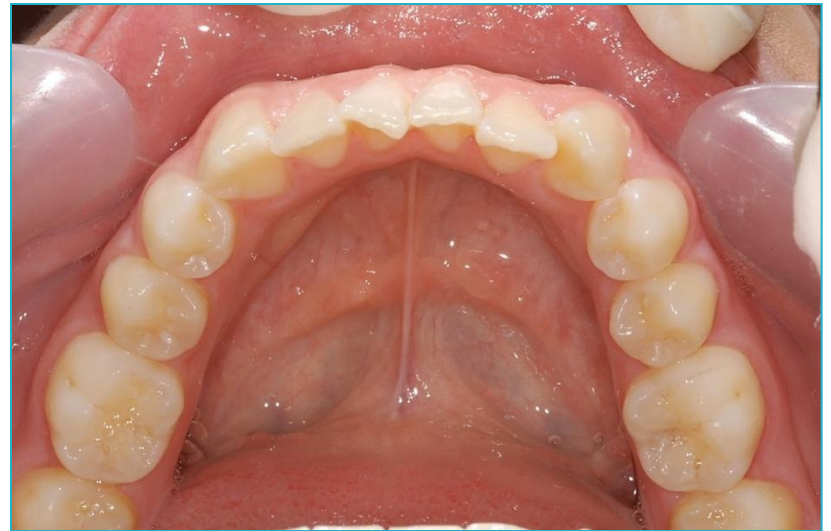

**Dr David Horobin used the 'In-Ovation C' aesthetic brace, without extractions.**





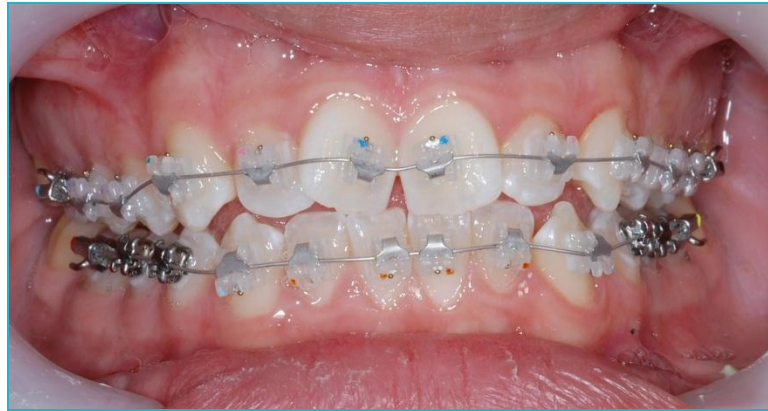

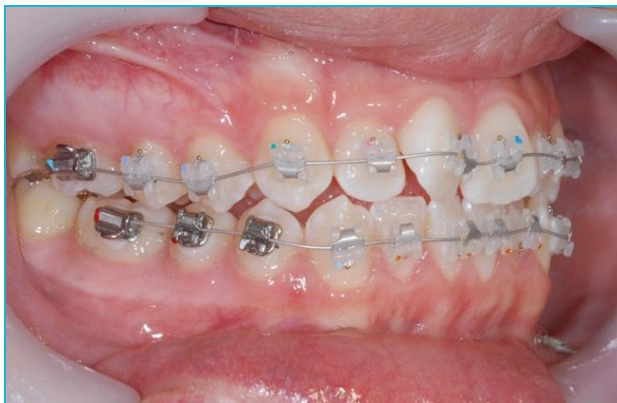

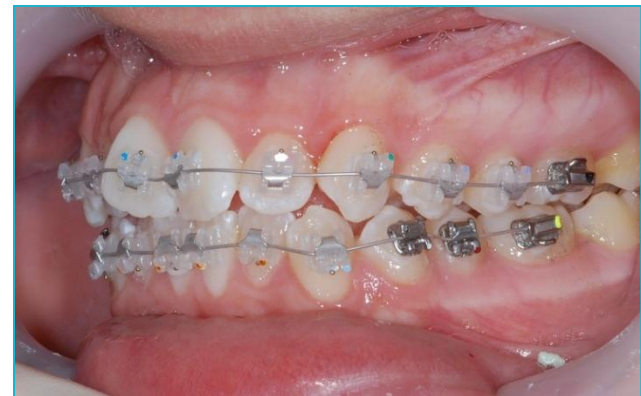

After 3 months





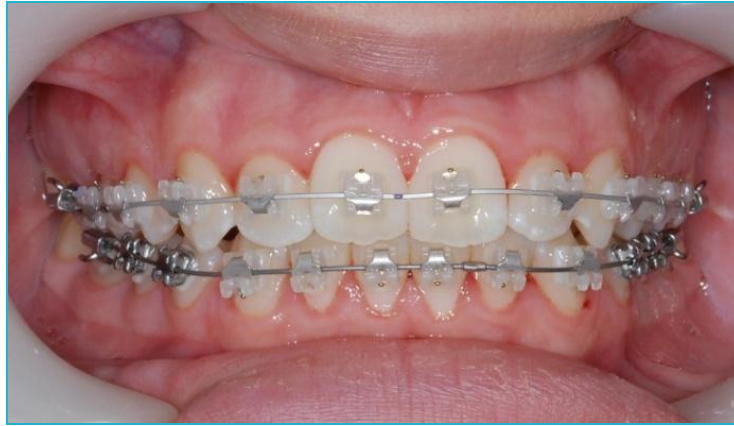

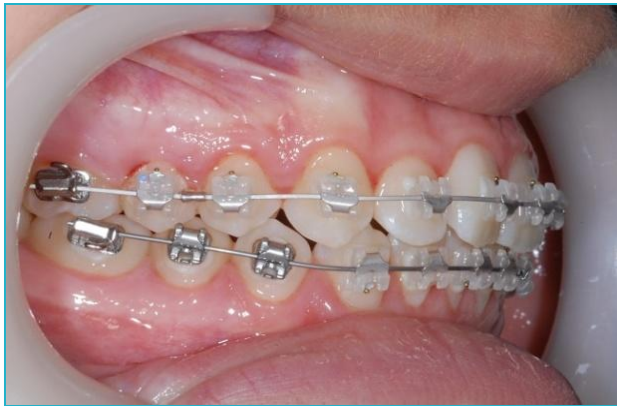

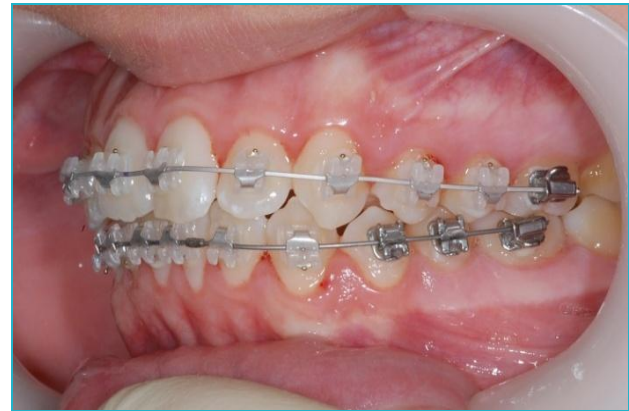

## Finished Result



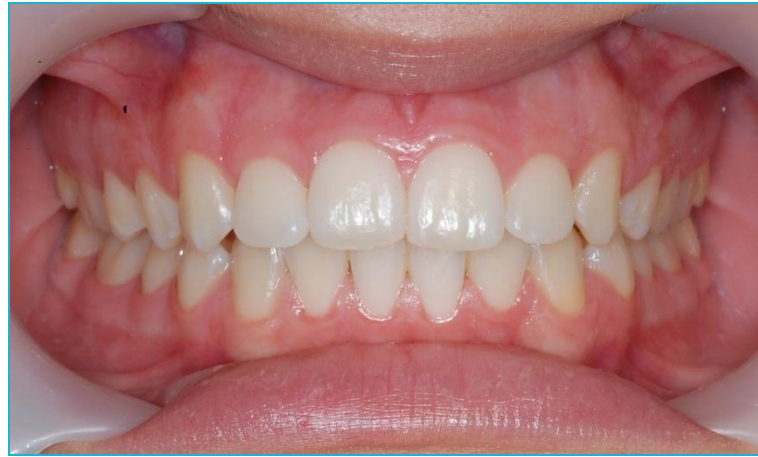

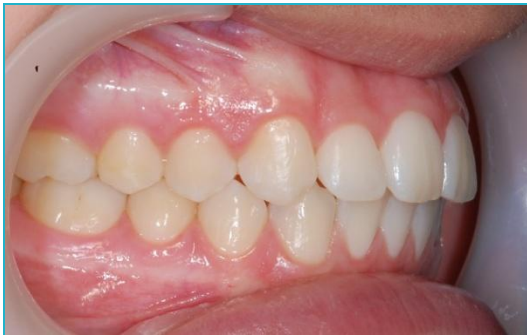

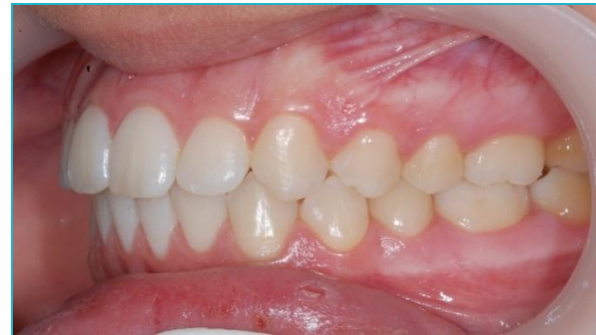

6 months treatment

**Before**



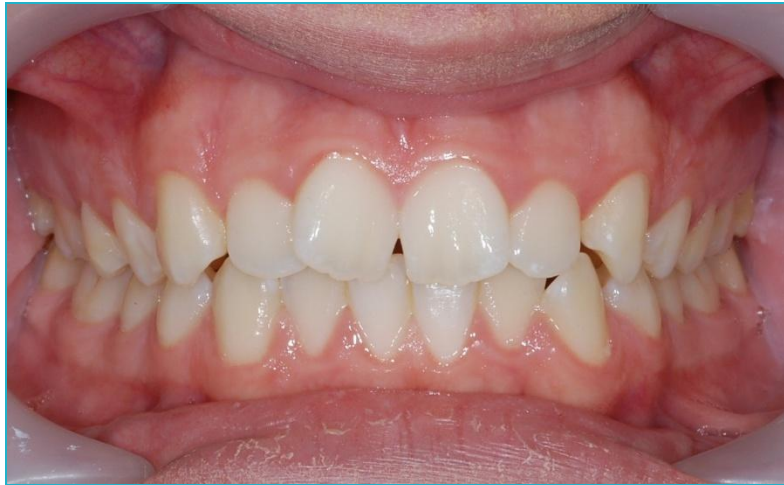

**After**



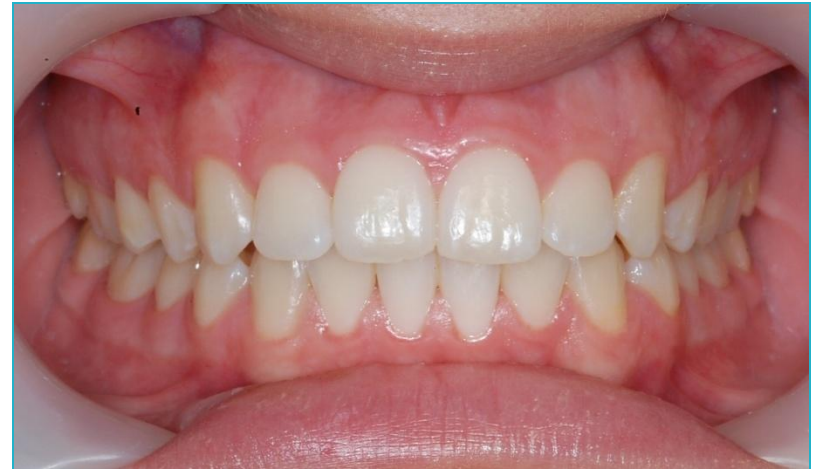

**Before**



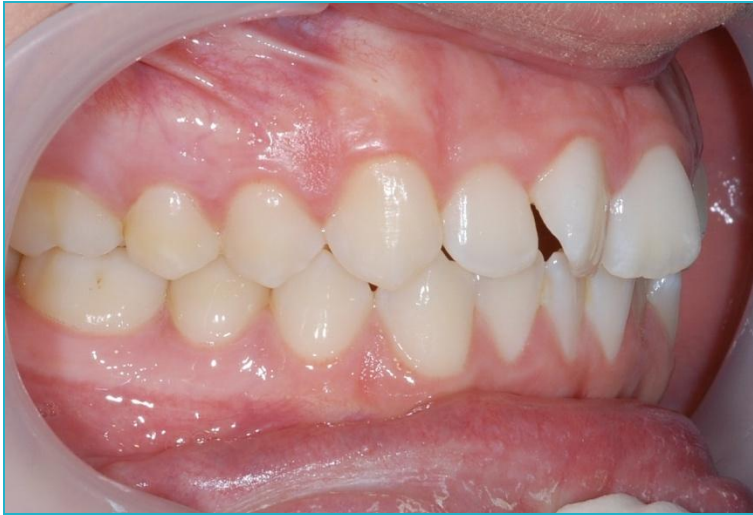

**After**





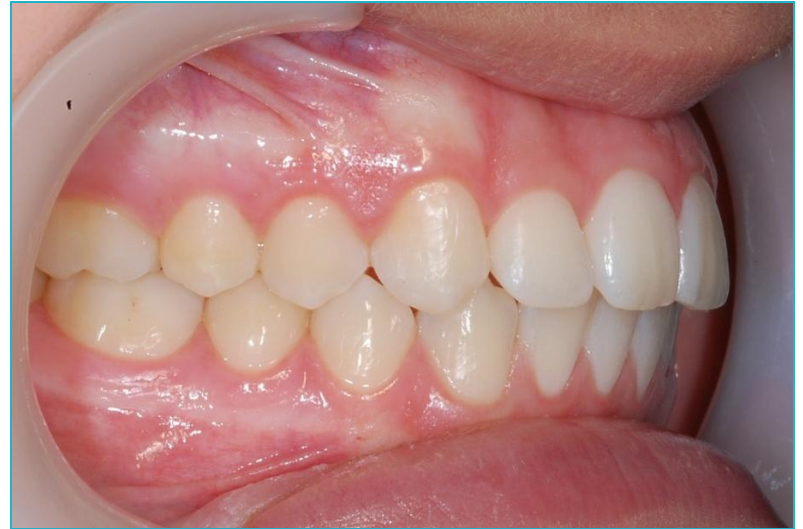

**Before**



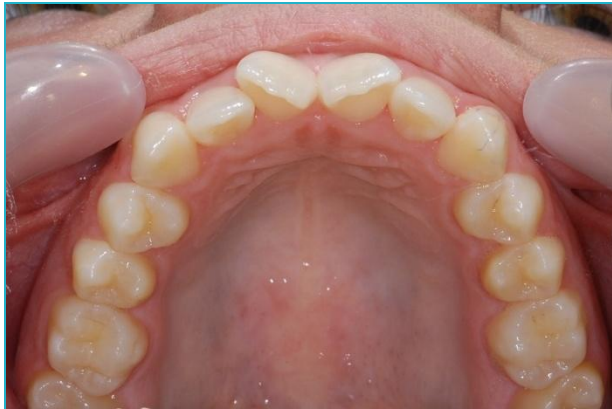

**After**



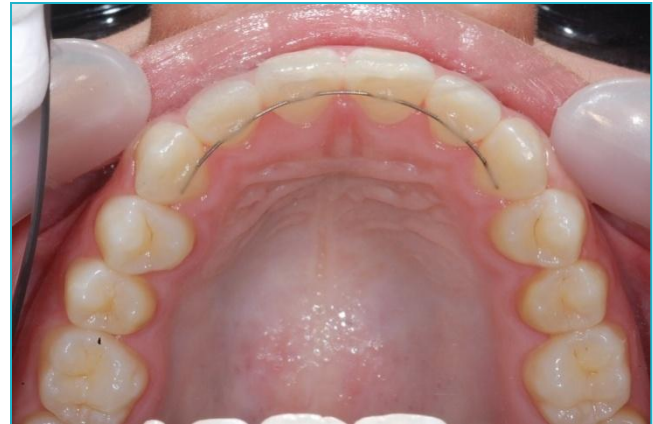

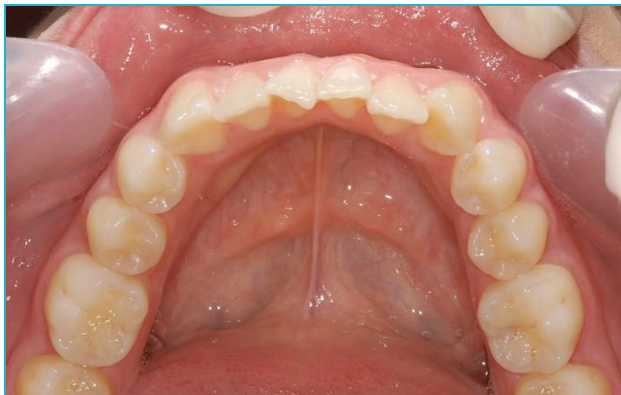

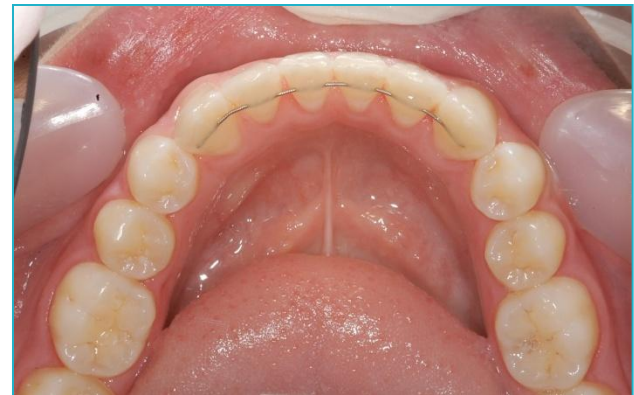

**Note the fixed retainers**

## Treatment sequence



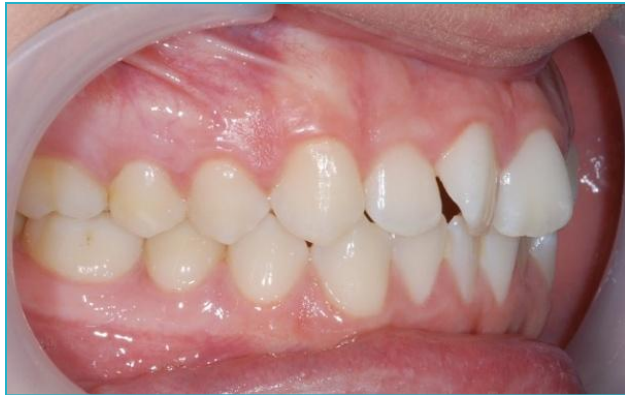

1



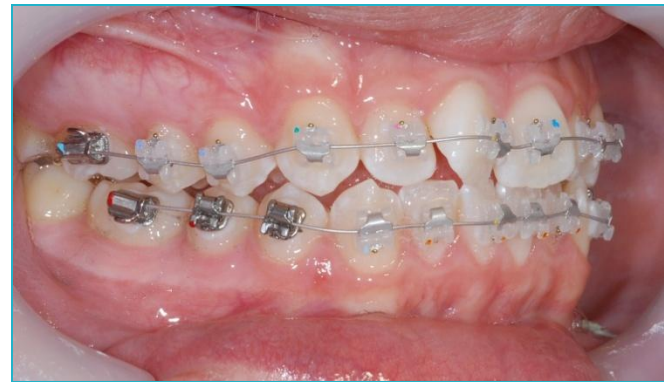

2

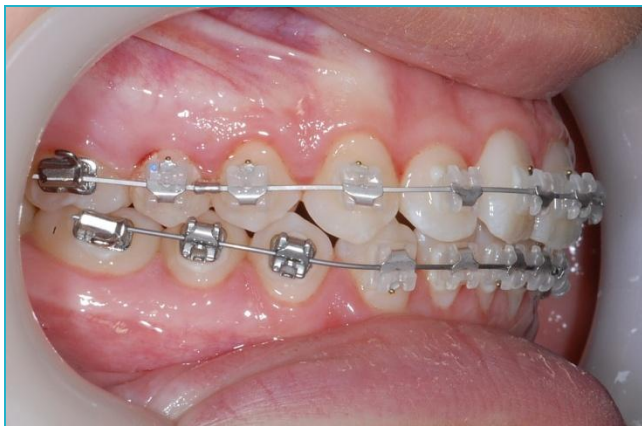

3



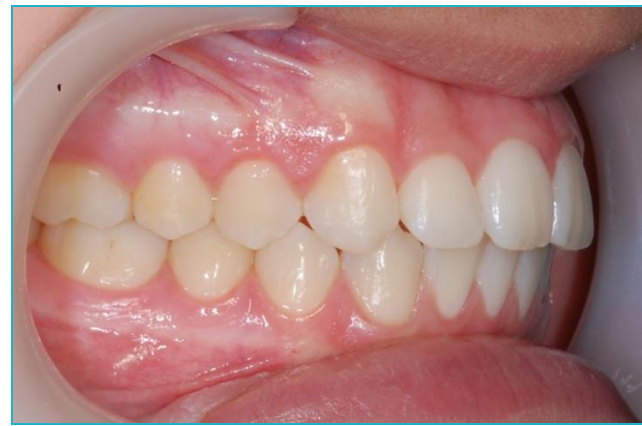

4

## Finished Smile



# Smile Created By



*Confidence in your smile*