



Confidence in your smile

presents



In-Ovation[®] C



Josie was concerned about the irregularity of her front teeth



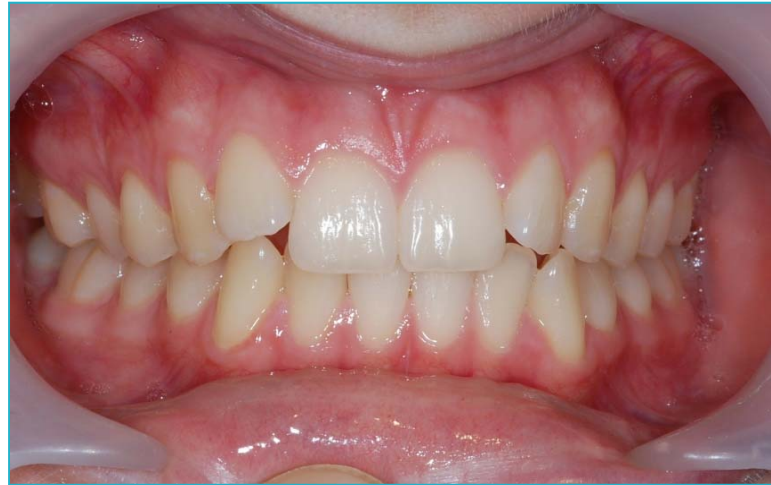

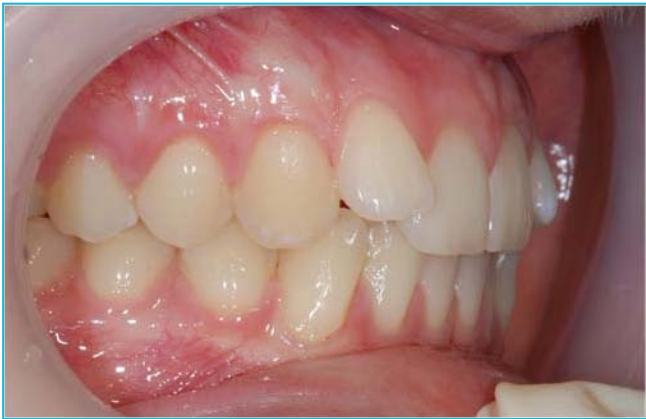

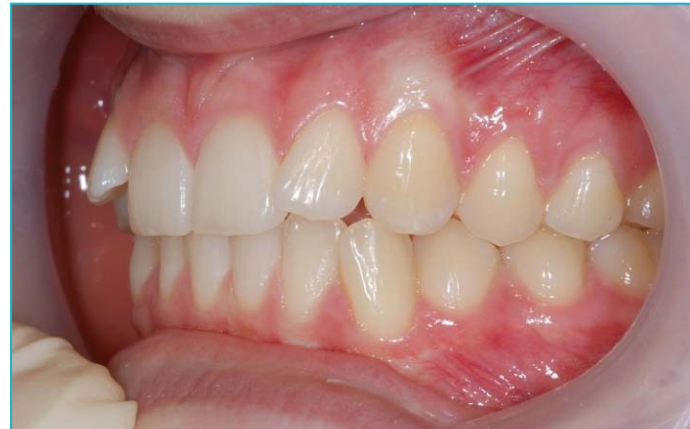

Upper and Lower – before treatment

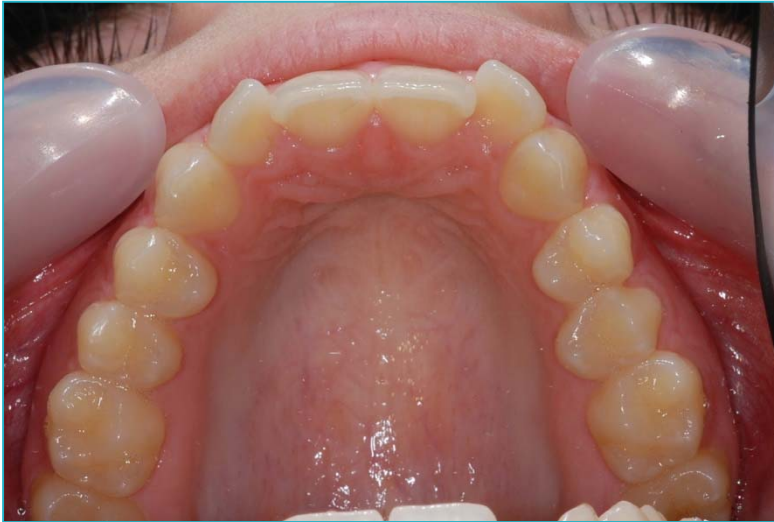

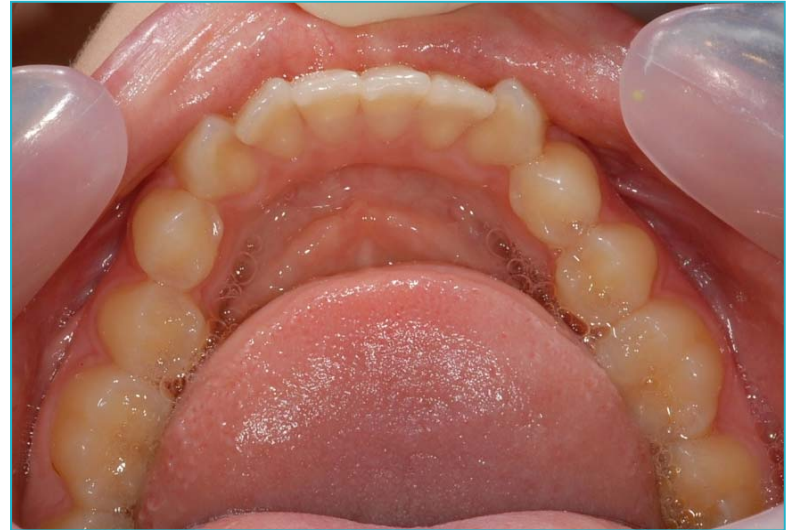

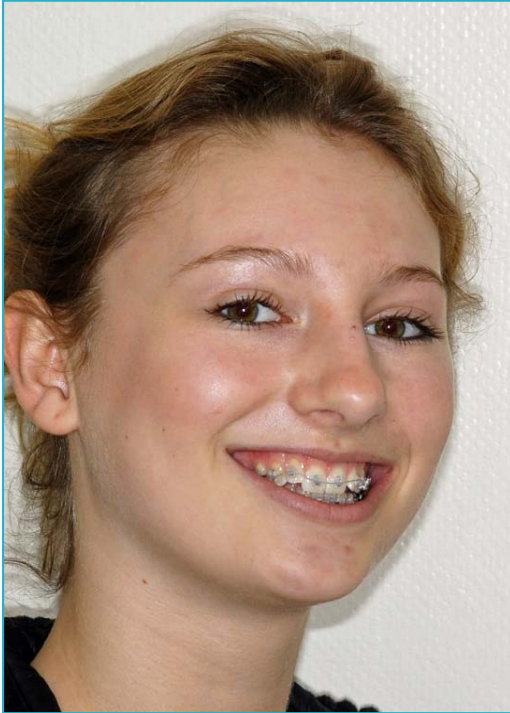

Dr David Horobin used the 'In-Ovation C' aesthetic brace, without extractions.



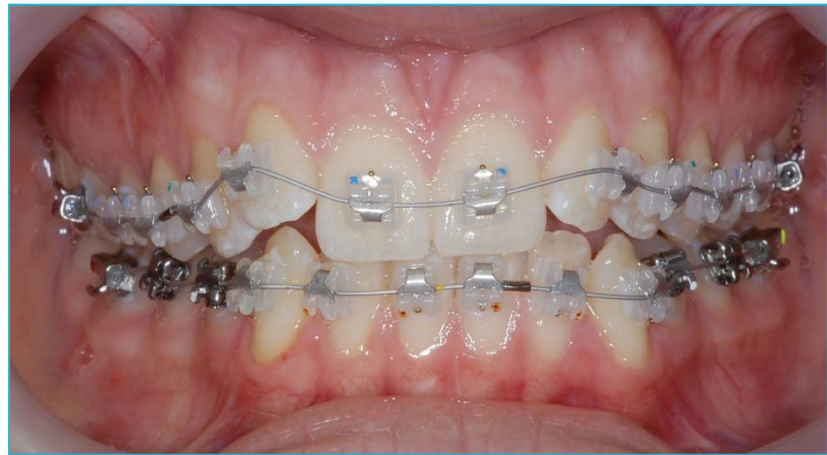

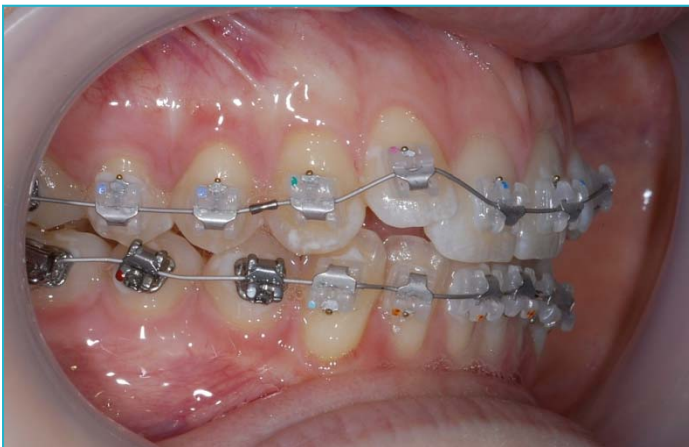

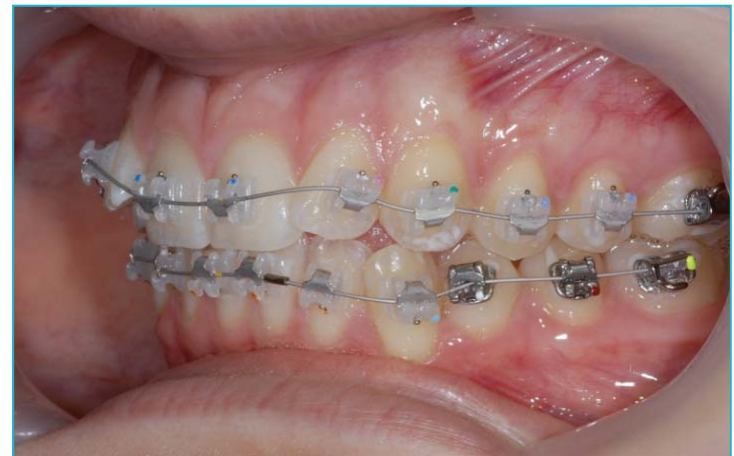

After 4 months





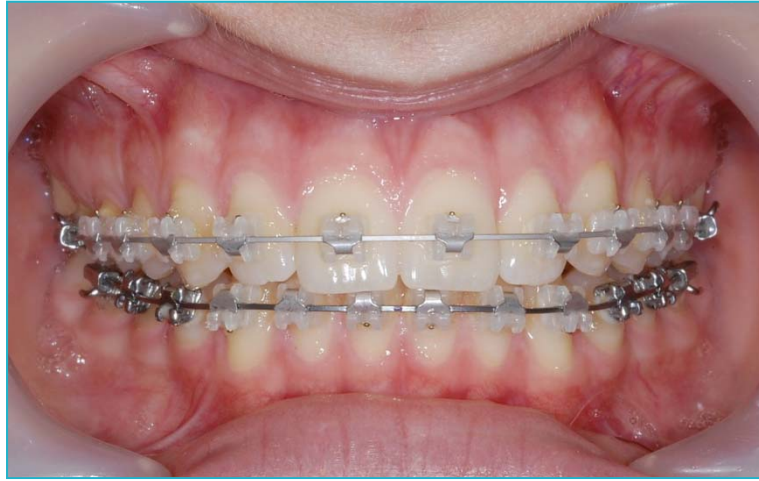

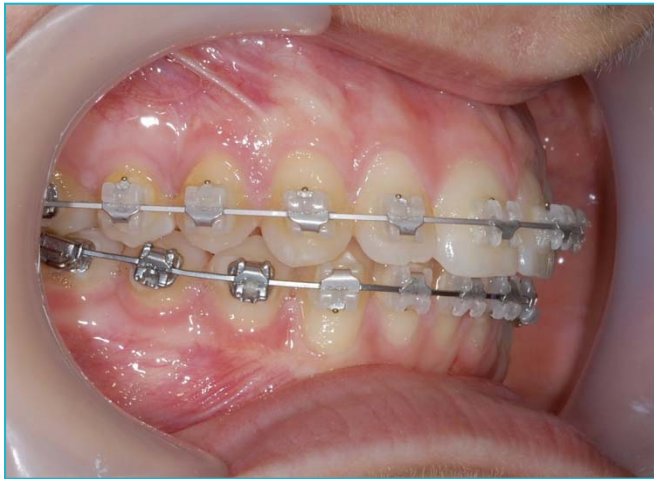

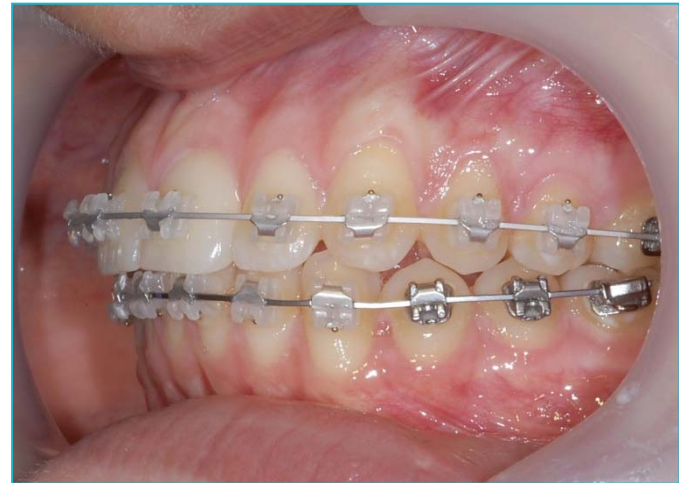

Finished Result



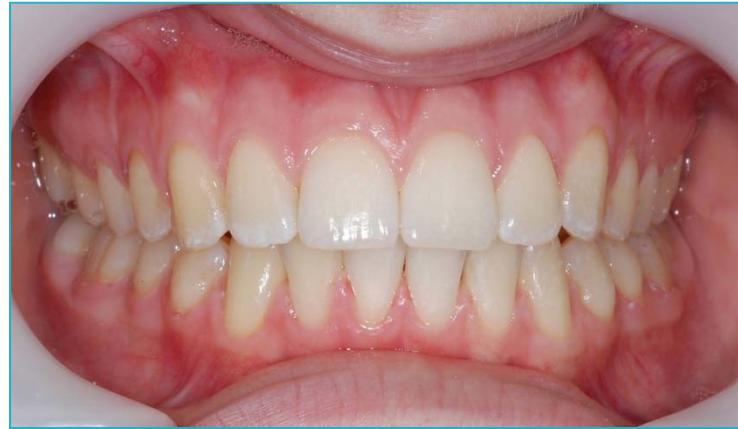

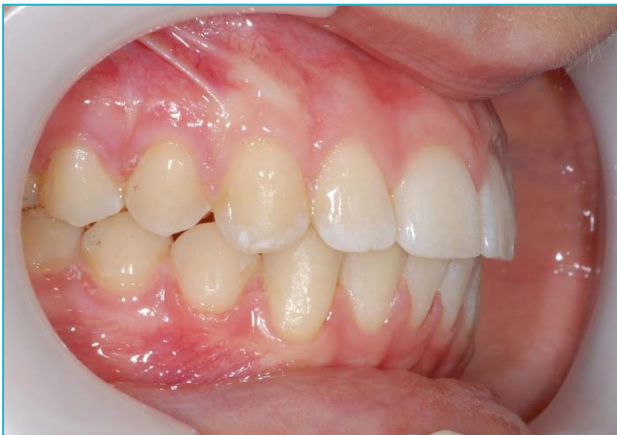

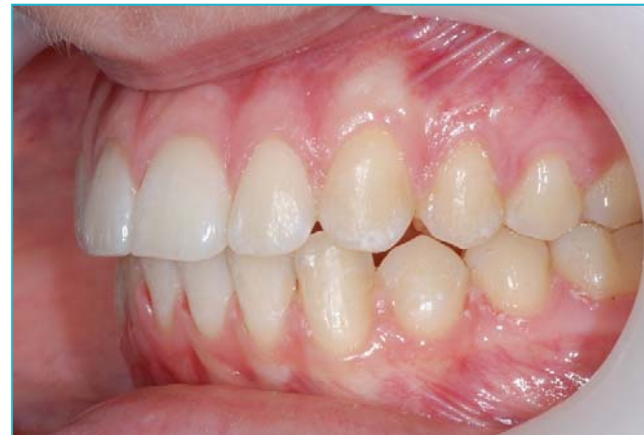

7 months treatment

Before



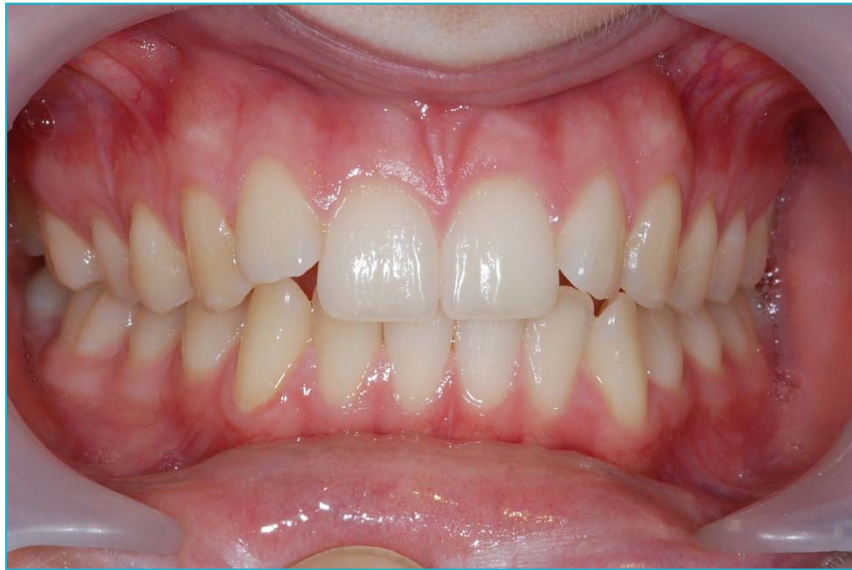

After



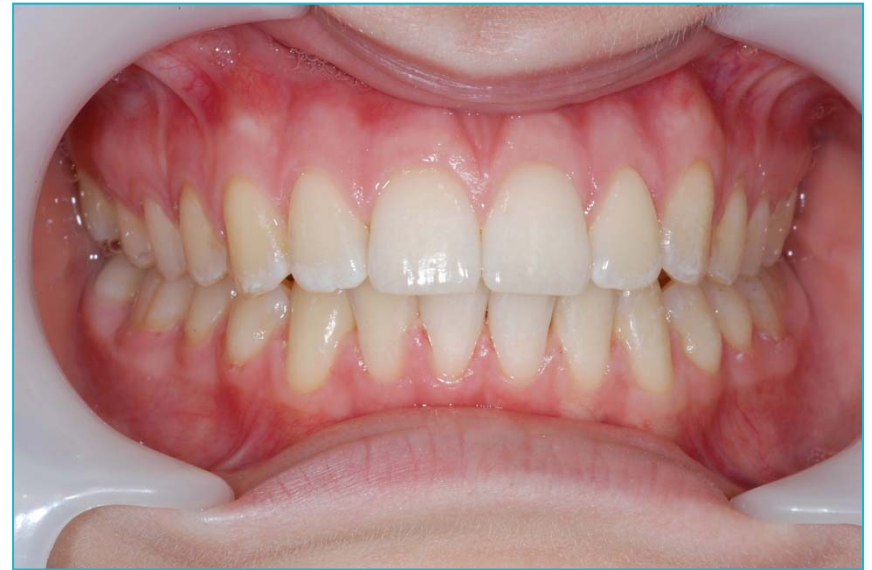

Before



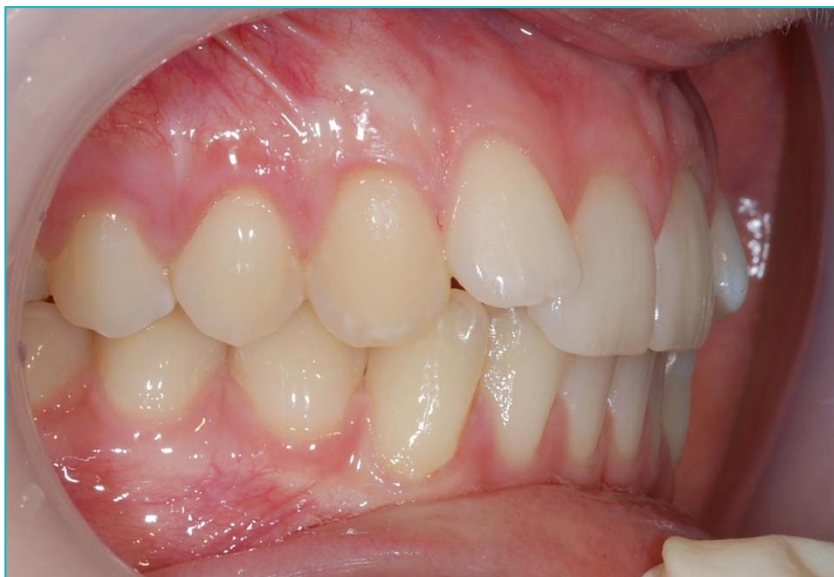

After



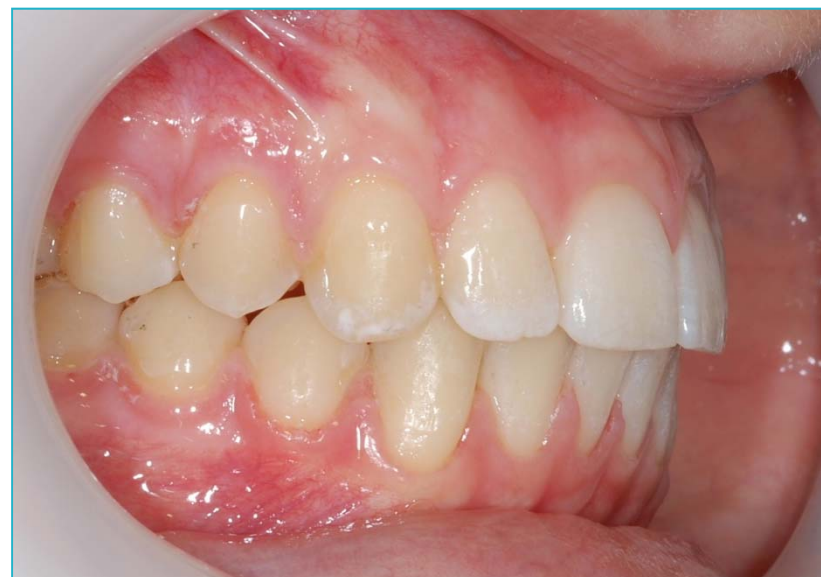

Before



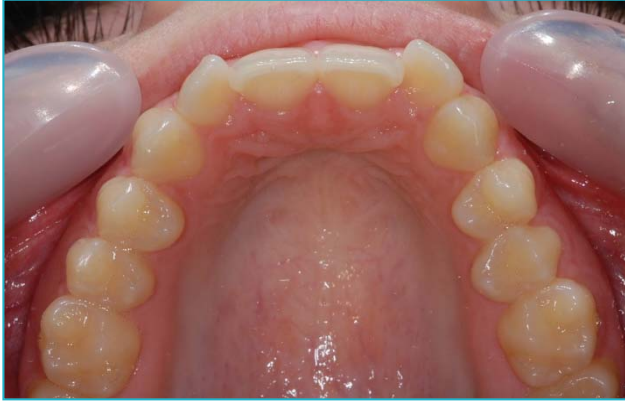

After



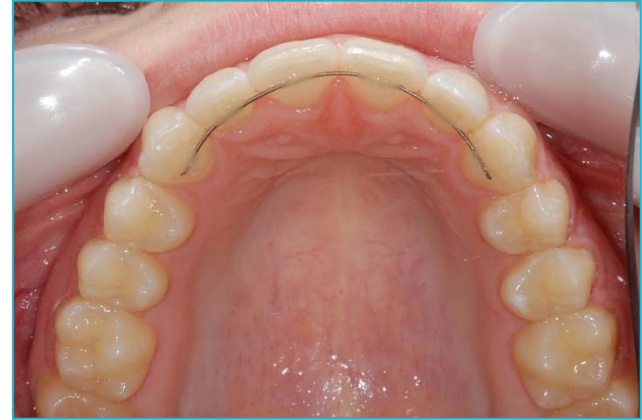

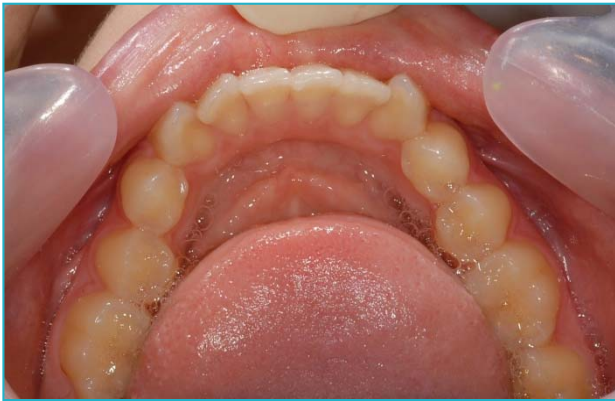

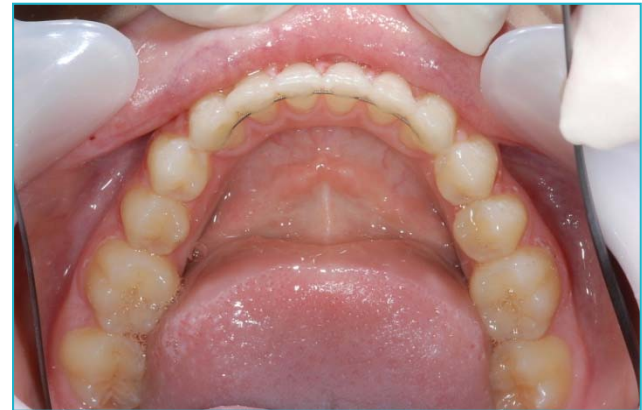

Before



After



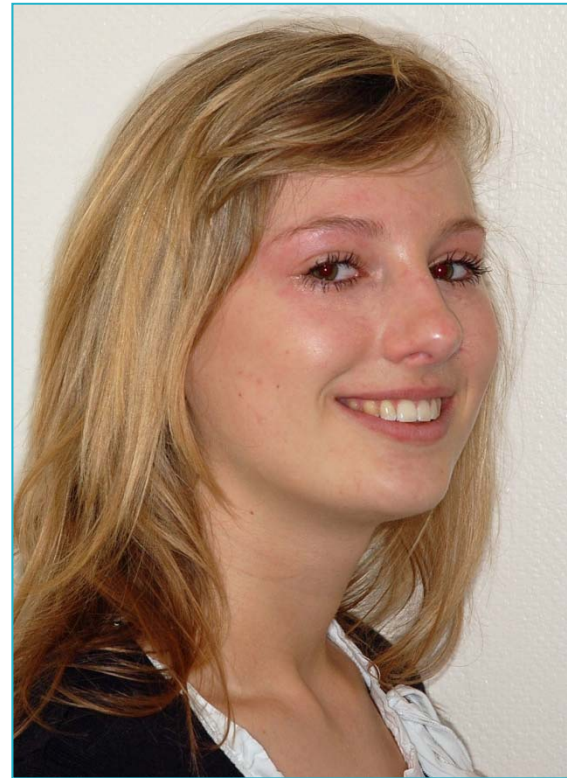

Treatment sequence



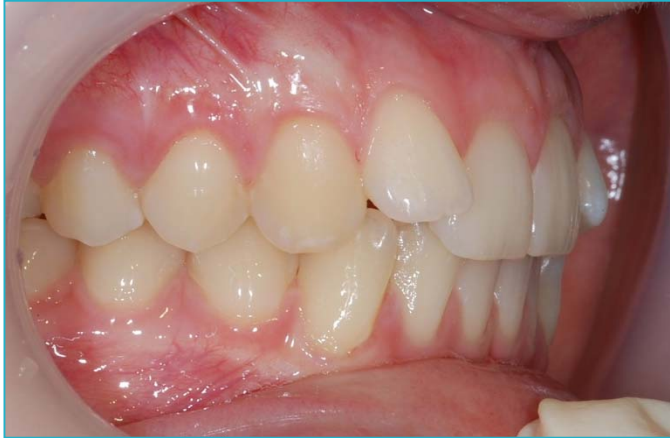

1



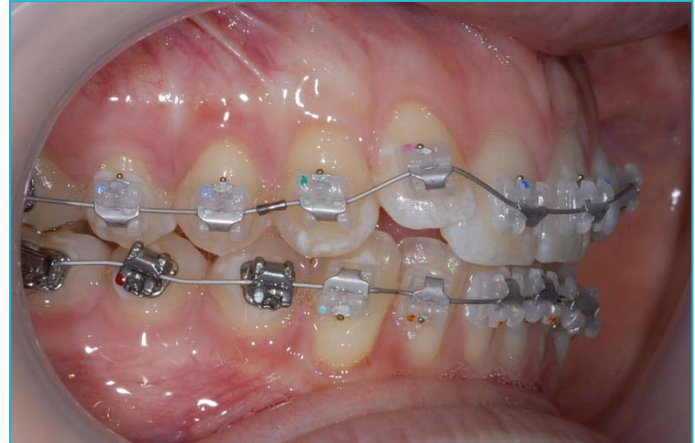

2



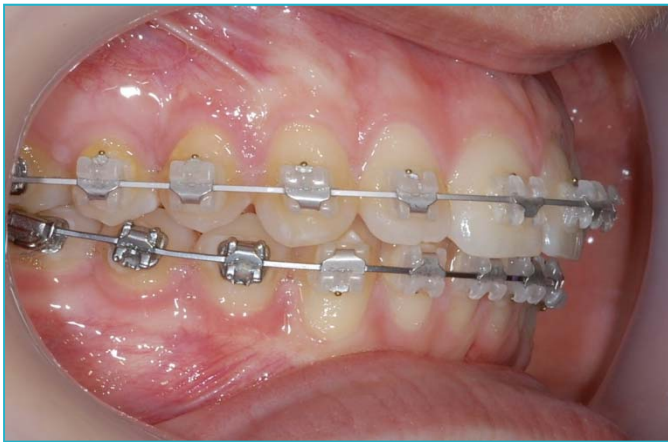

3



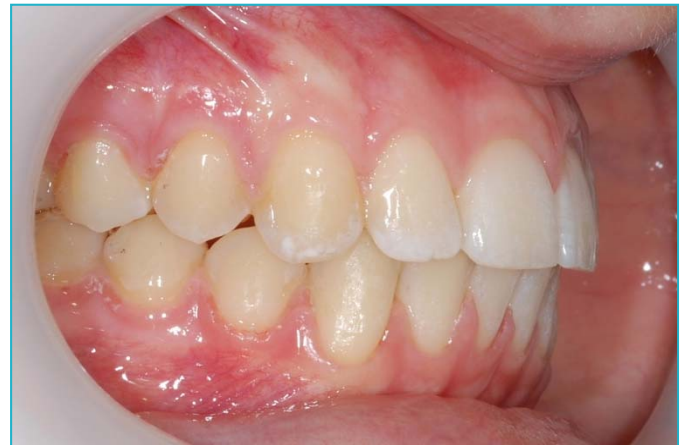

4

Smile Created By



Confidence in your smile