

## Lingual Appliance

Nicola was concerned about the irregularity of her lower front teeth.

Treatment was complete after 11 months using the 2D Lingual appliance, without extractions.



*Nicola*



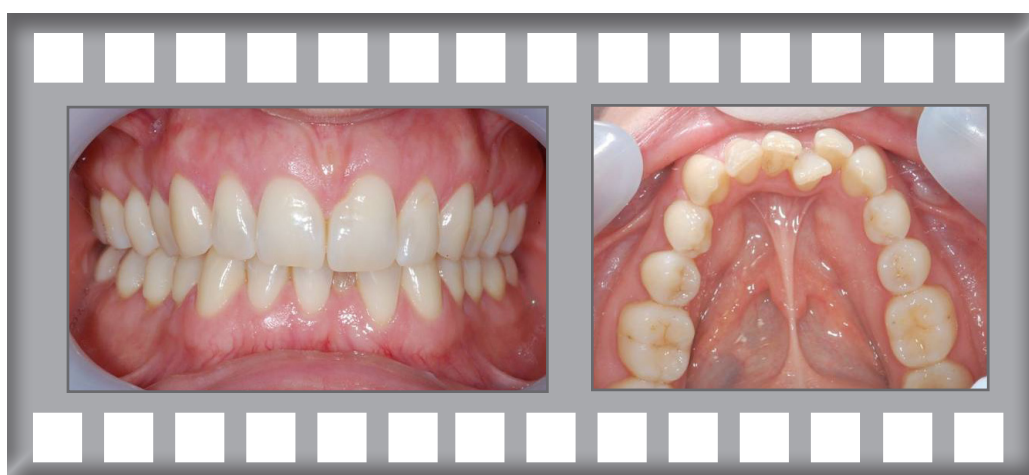

The lower teeth were irregular.



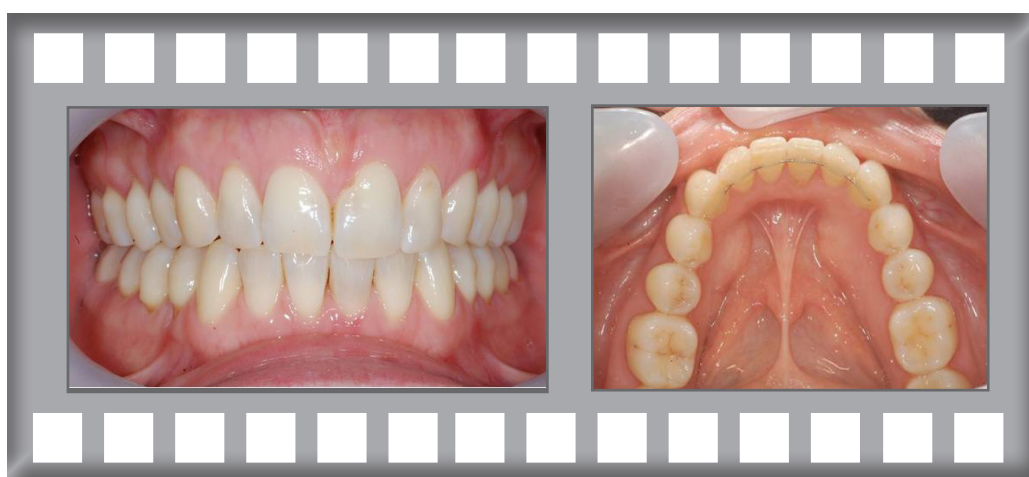

Treatment was complete after 11 months.

# Lingual Appliance Case History



Before



After

Treatment was complete after 11 months using the 2D lingual system, without extractions.

## Below:

The 2D Lingual fixed brace was used – Lower Arch progress



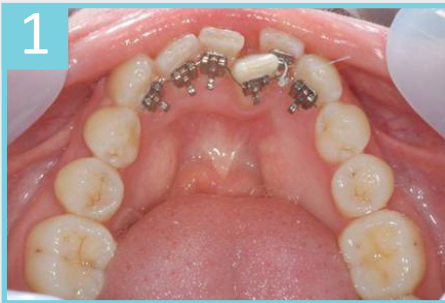

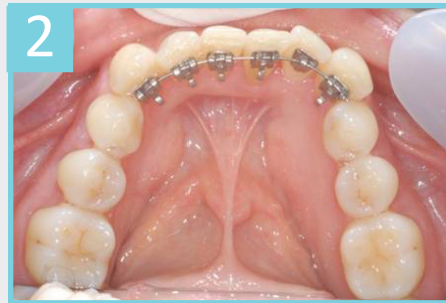

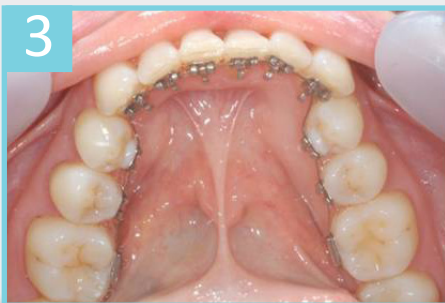

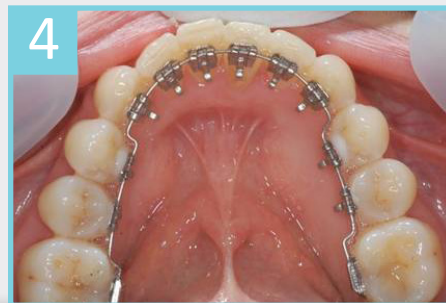

Before



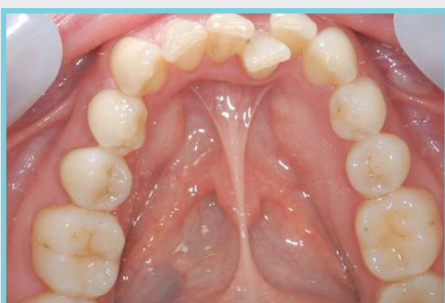

After



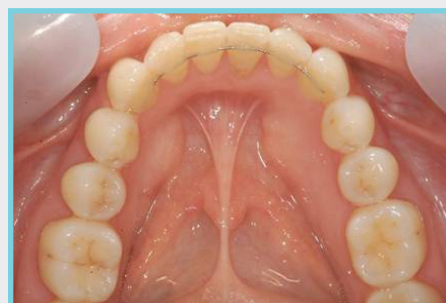

Note fixed retainers

