

Lingual Appliance

Julie was concerned about slight malalignment of her front teeth.

Treatment was complete after 10 months using the 2D Lingual appliance, without extractions.



Julie



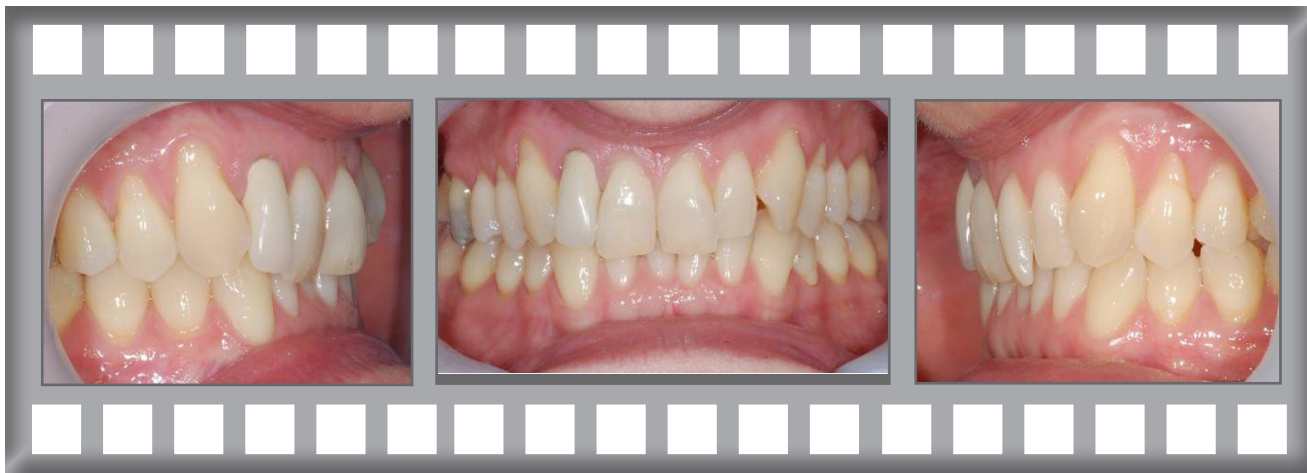

Before treatment.



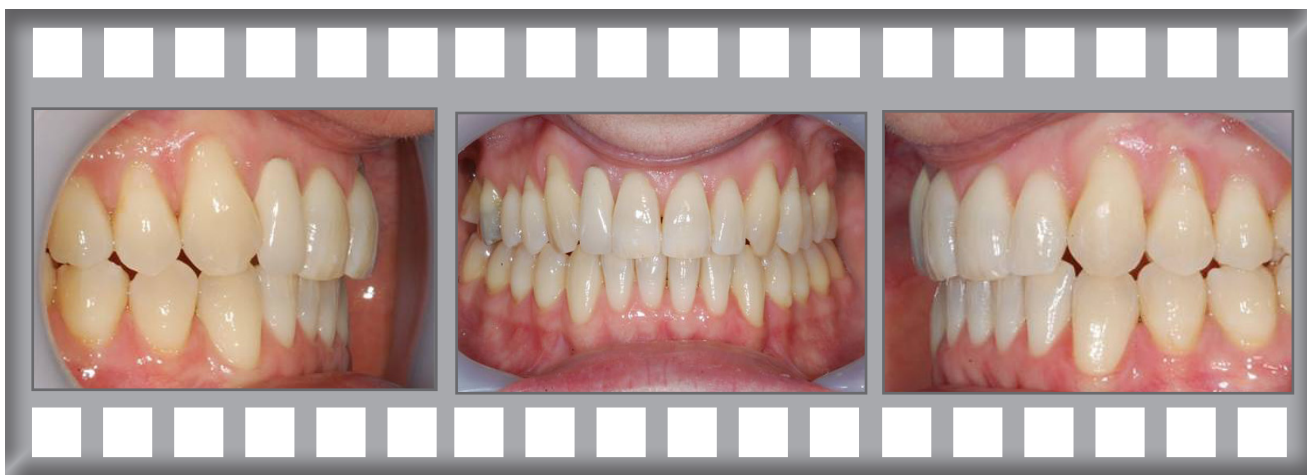

Finished result after 10 months.

2D Lingual Case History



Before



After

Julie was delighted with her result.

This system is perfect for adult patients requiring minor tooth movement, who want a completely invisible brace.

Upper arch sequence



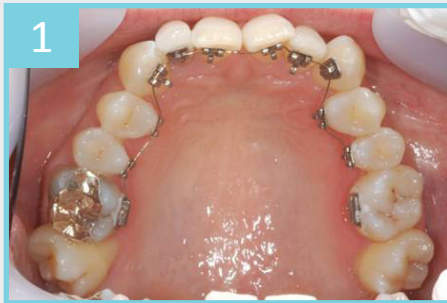

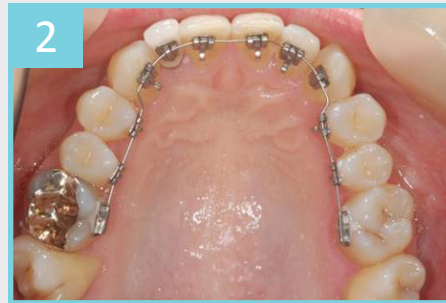

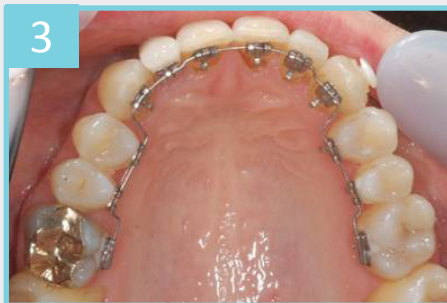

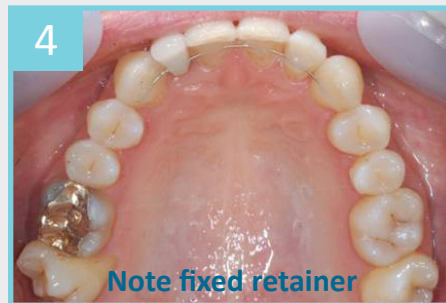

Lower arch sequence

