

## Lingual Appliance

At 54 Jenny was concerned about the slight malalignment of her front teeth.

Treatment was complete after 17 months using the 2D Lingual appliance, without extractions.



*Abbie*



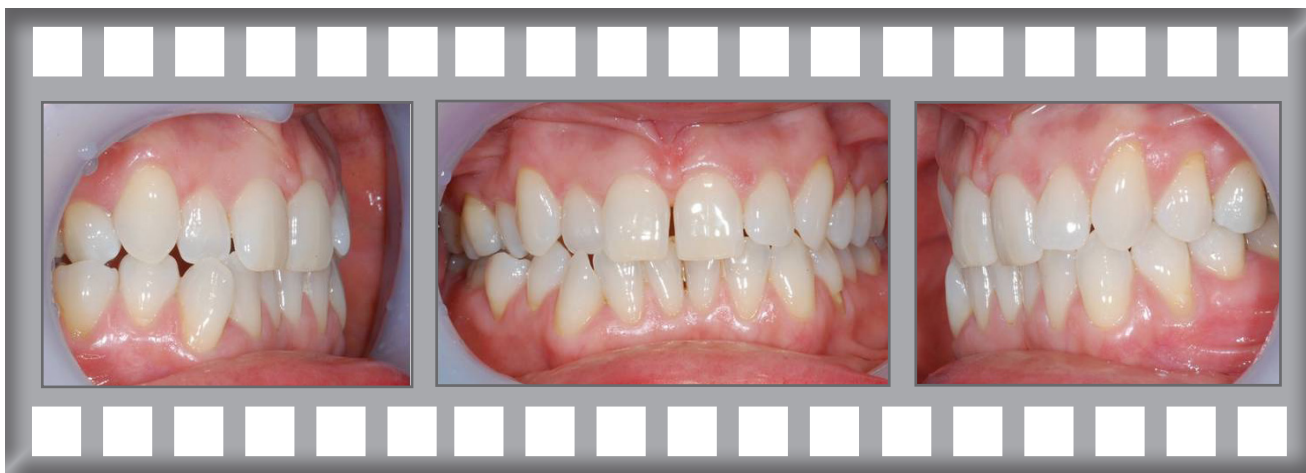

Before treatment.



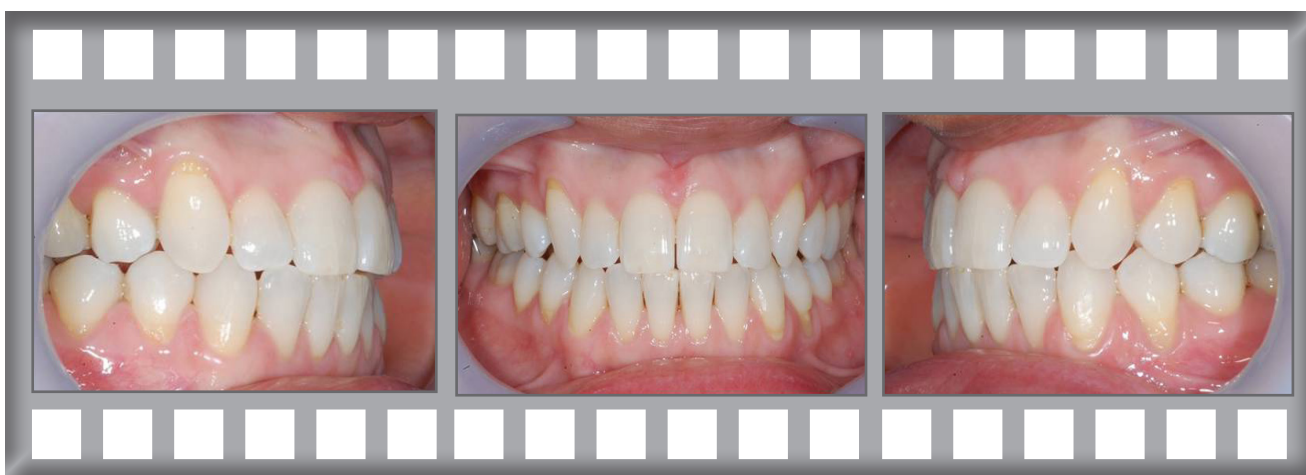

Finished result after 17 months.

# 2D Lingual Case History



Jenny was delighted with her result.

This system is perfect for adult patients requiring minor tooth movement, who want a completely invisible brace.

## Upper arch sequence



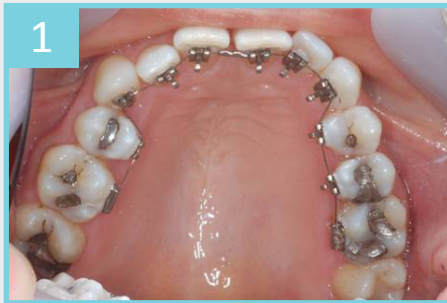

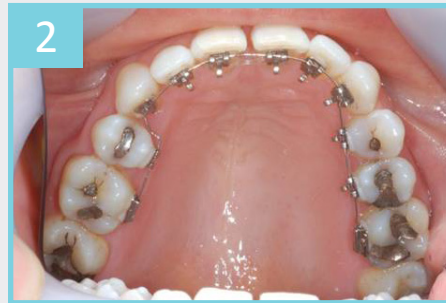

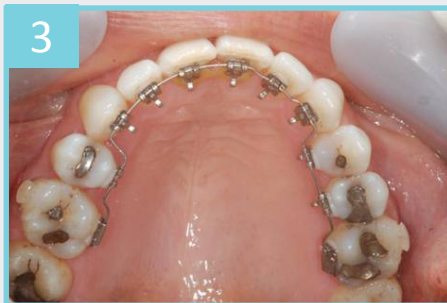

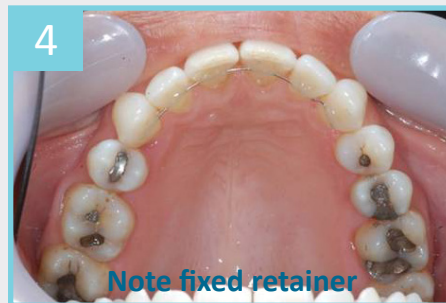

## Lower arch sequence

