



Confidence in your smile

presents

DAMON[®]**3**
MX

**Natasha presented at 12 years of age with
a crowded dentition**





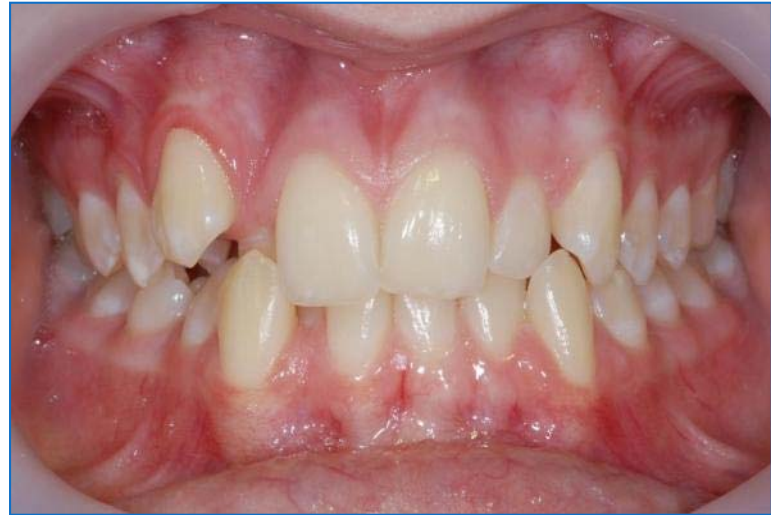

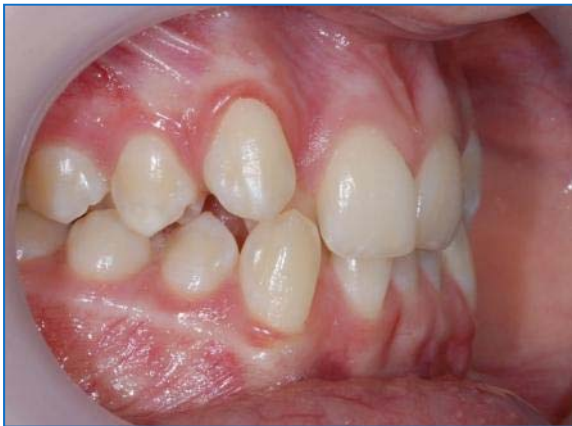

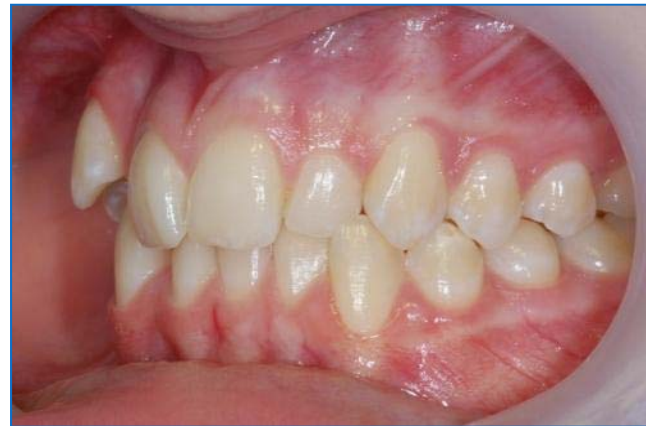

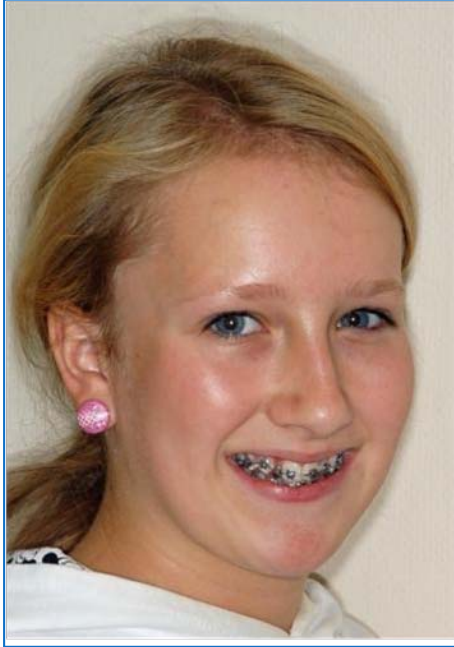

Dr David Horobin treated the case with the Damon 3MX Brace without extractions



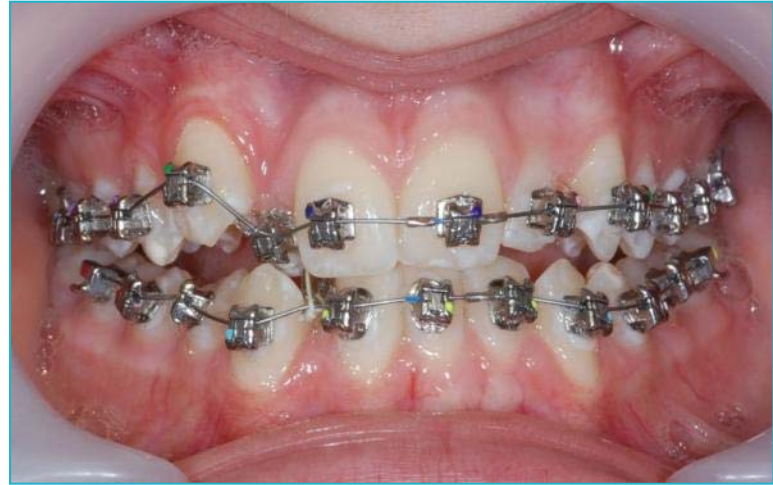

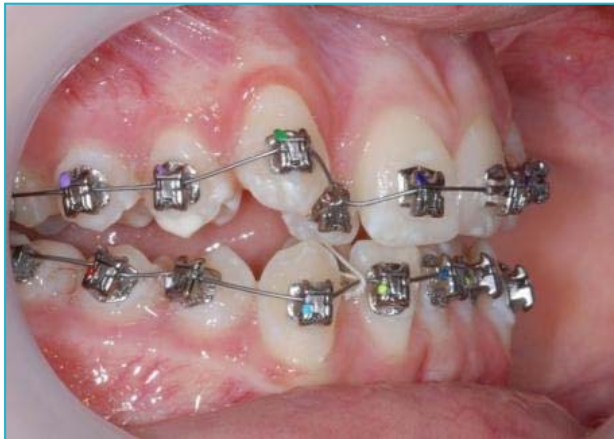

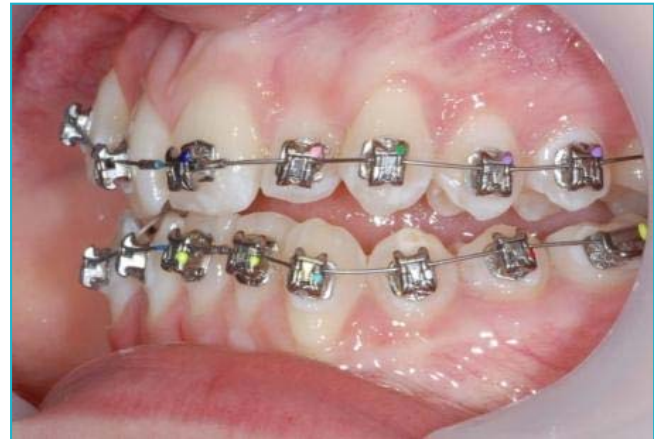

Progress after 3 months



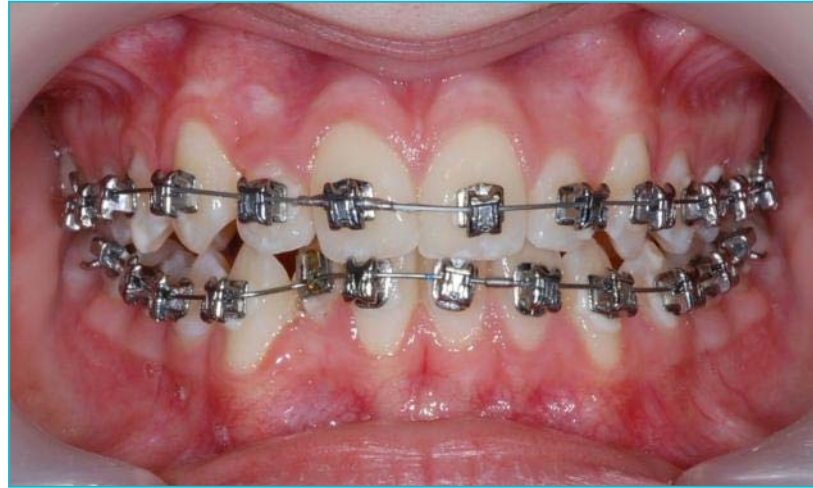

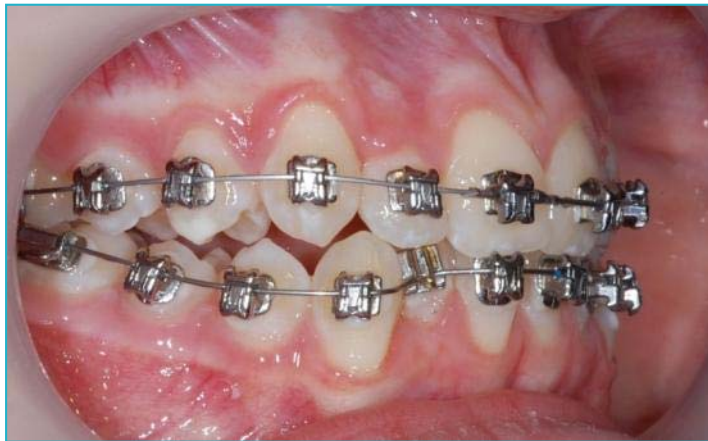

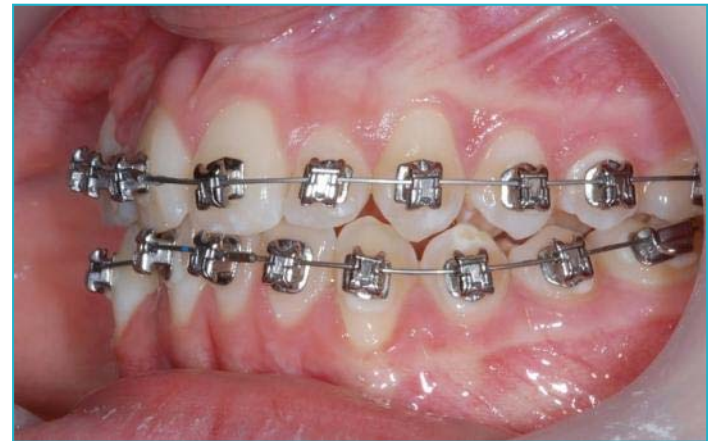

Progress after 12 months





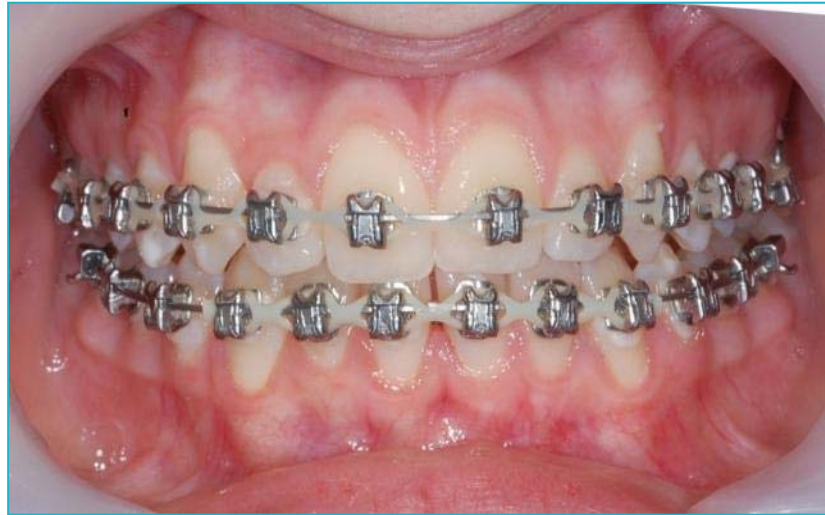

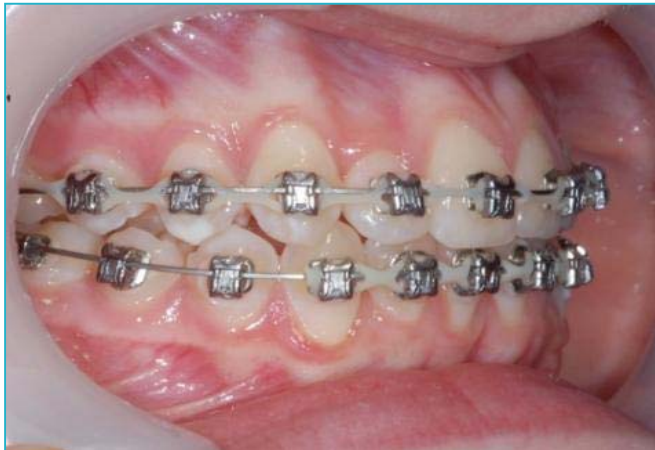

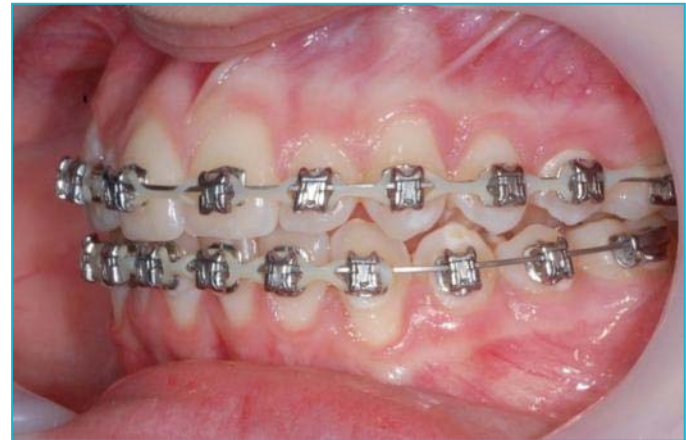

**Finished Smile
after 14 months**



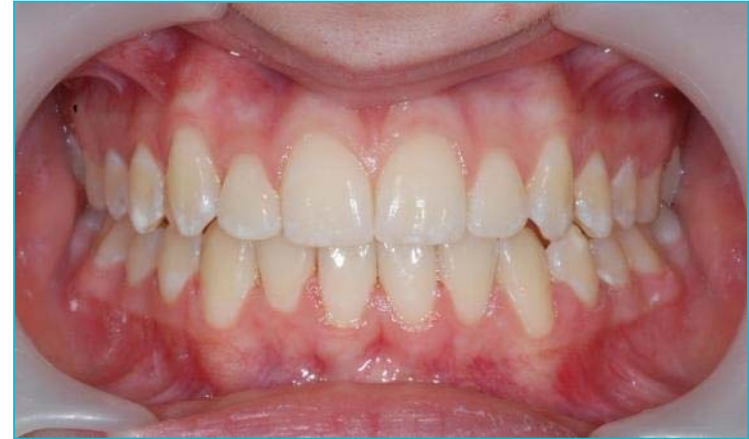

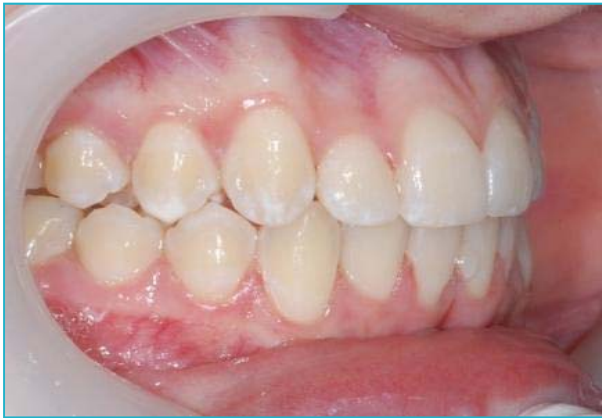

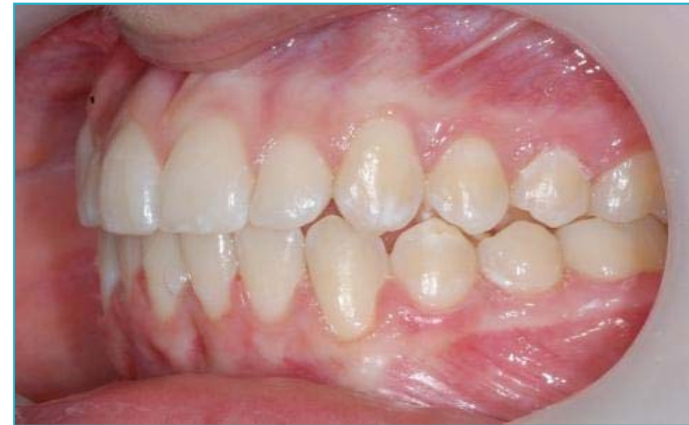

Before



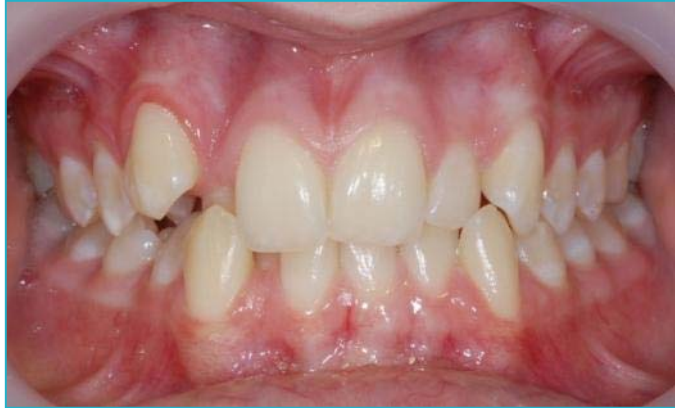

After



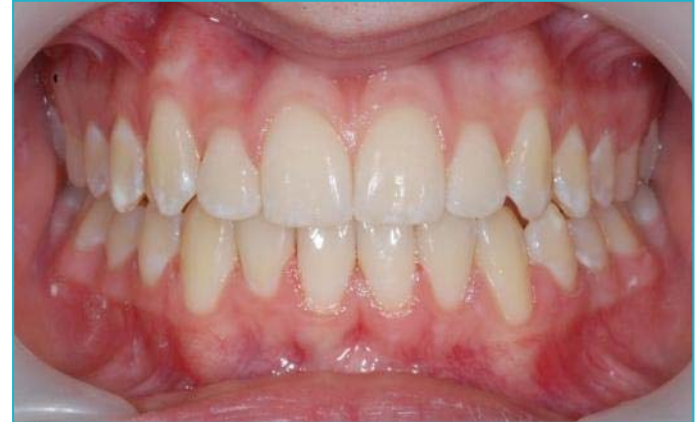

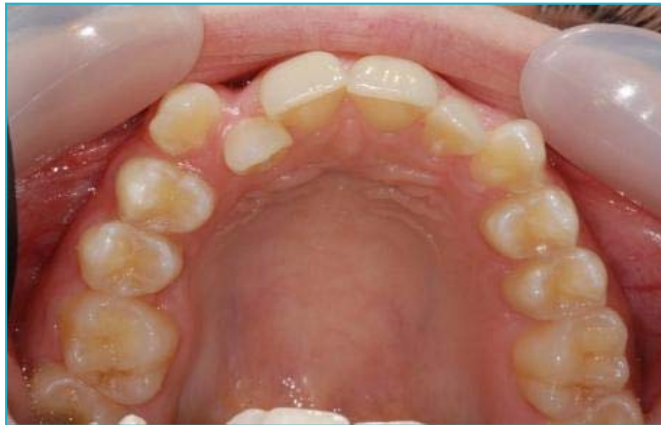

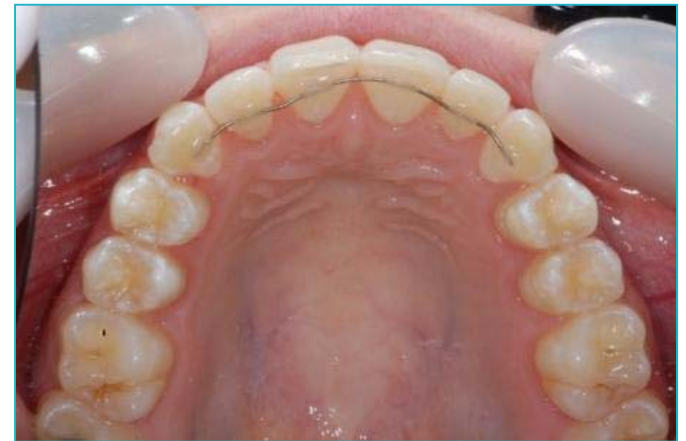

Note the fixed retainer

Before



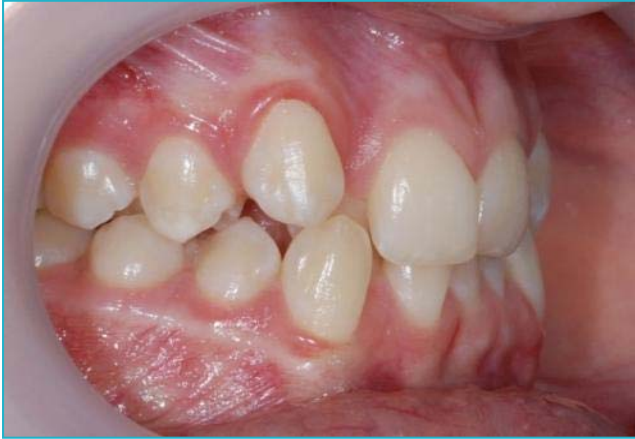

After



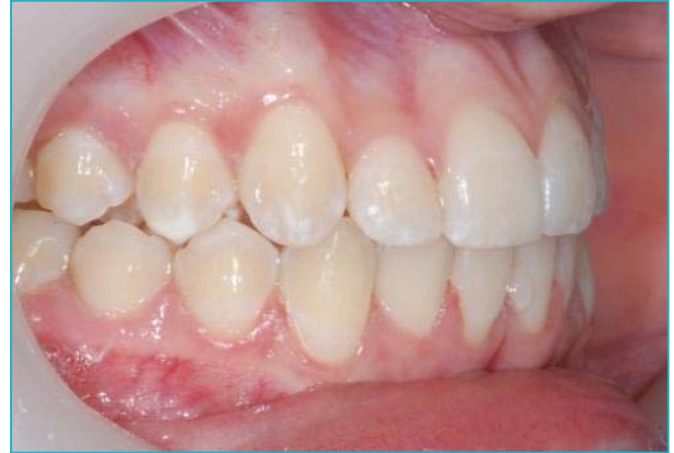

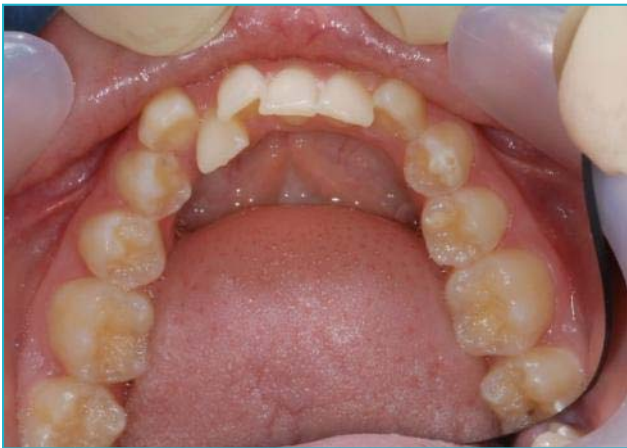

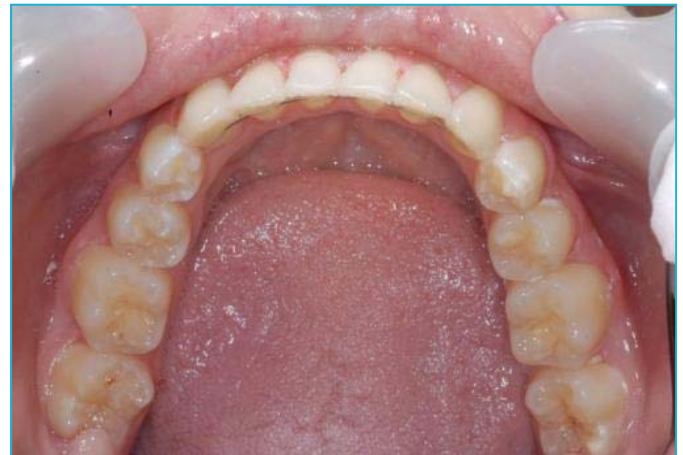

14 months treatment, without extractions

Before



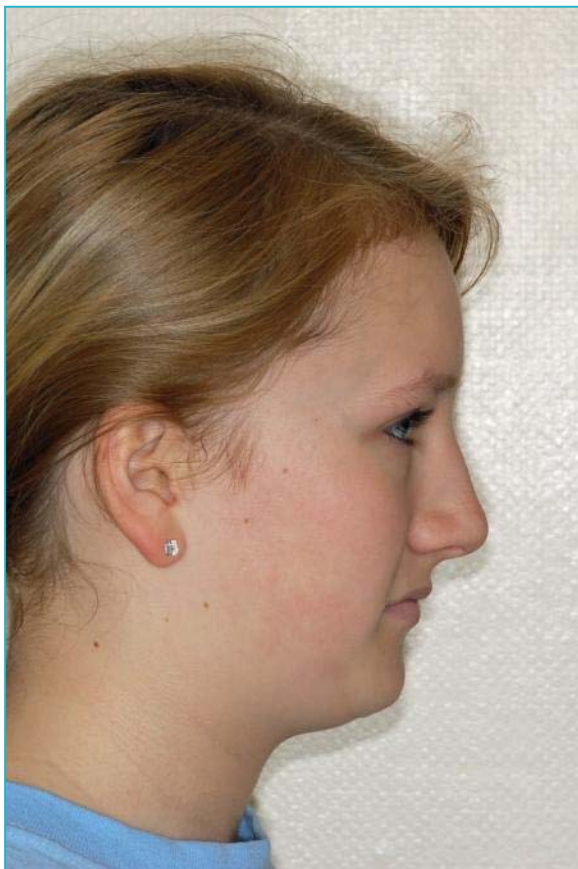

After



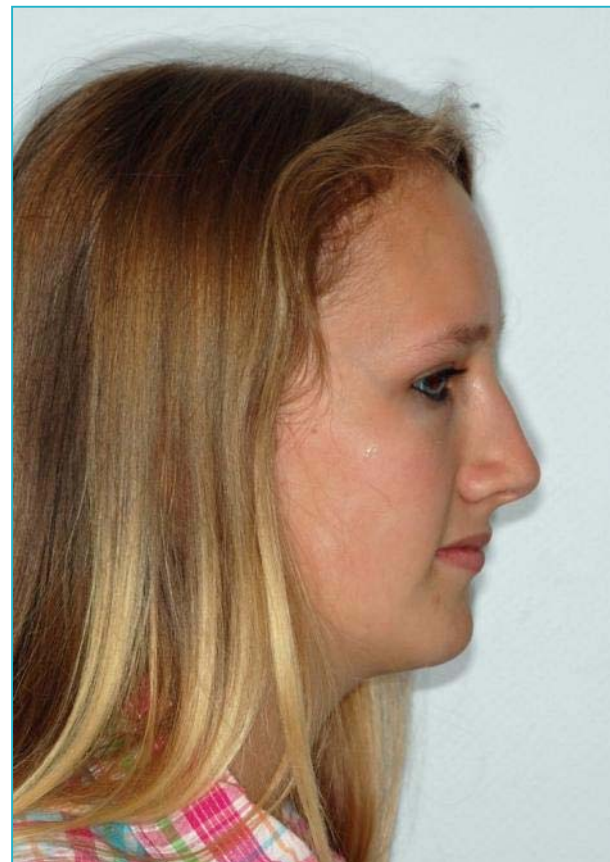

**Note the improved facial
profile**

Upper arch sequence



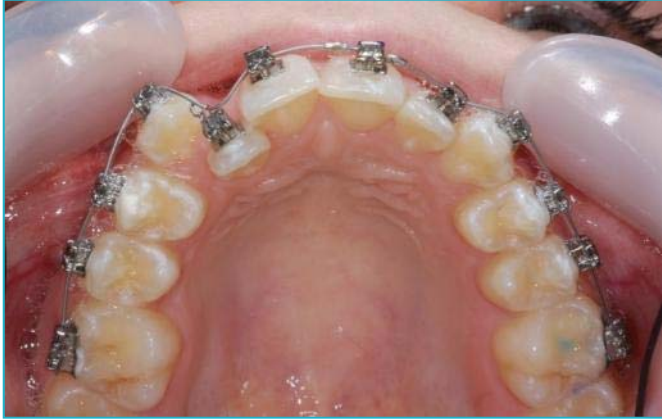

1



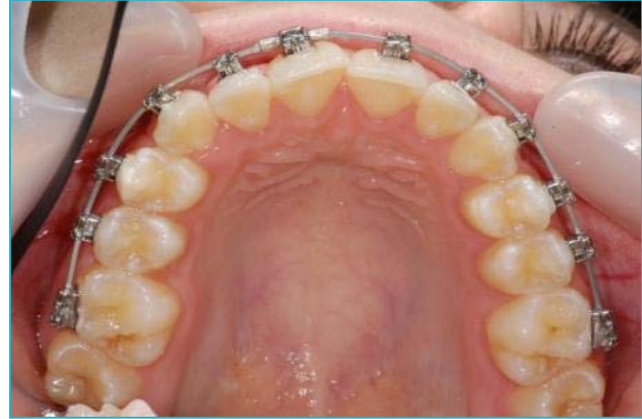

2



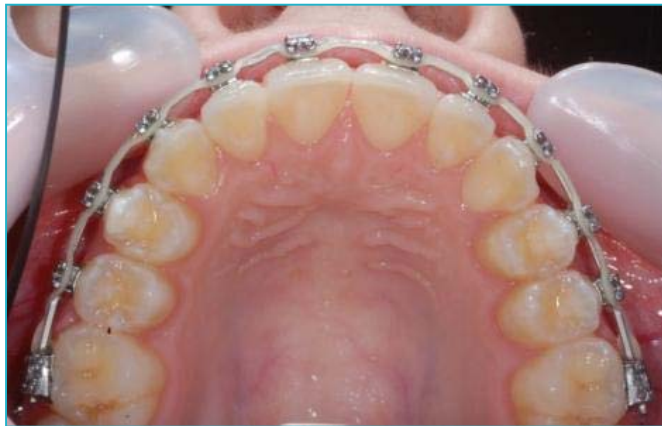

3



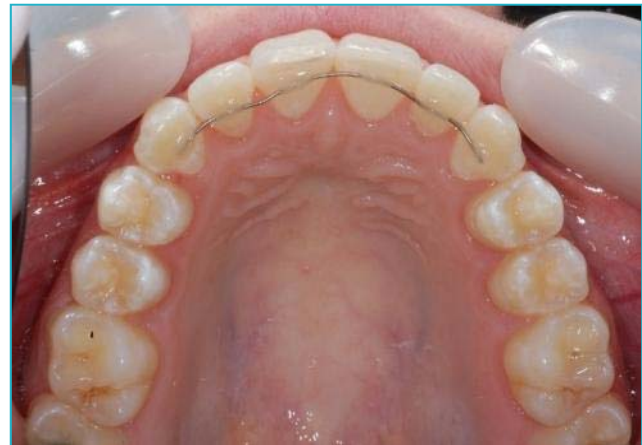

4



Smile Created By



Confidence in your smile