



*Confidence in your smile*

presents

**DAMON**<sup>®</sup>**3**  
**MX**

At 11 years of age, Andrew was very concerned about the appearance of his teeth which were crowded, with a deep overbite.





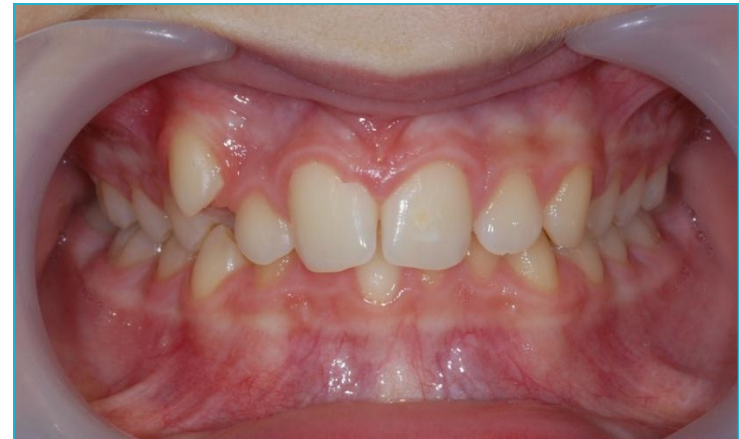

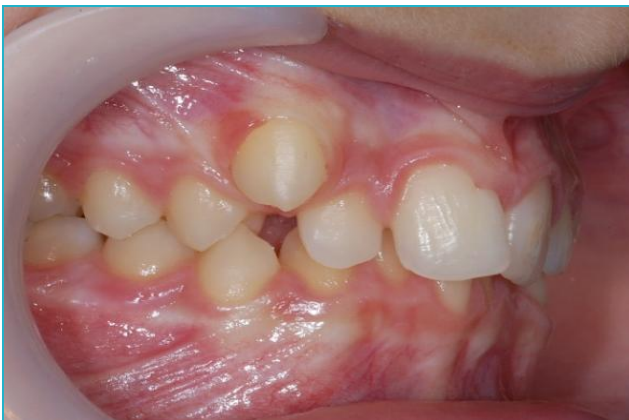

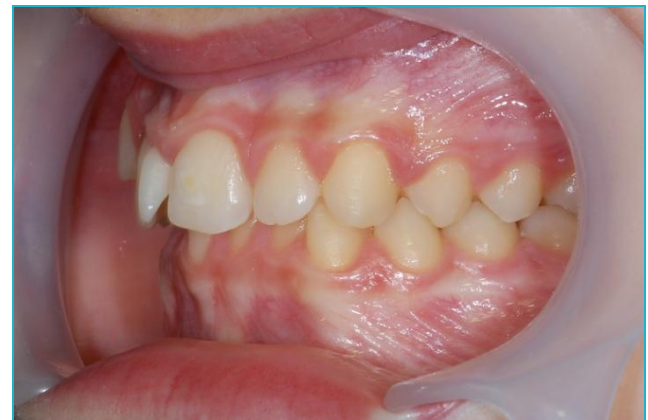

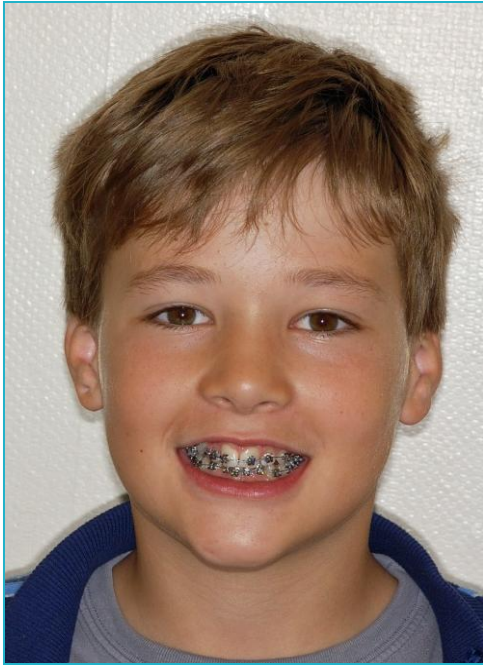

**Dr David Horobin treated the case with the Damon 3Mx Brace, without extractions.**



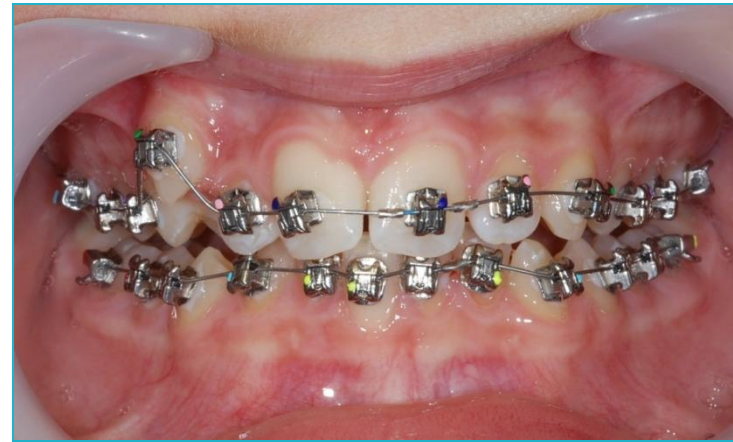

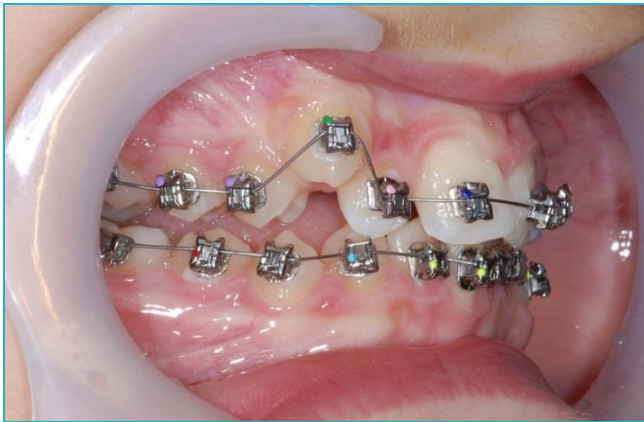

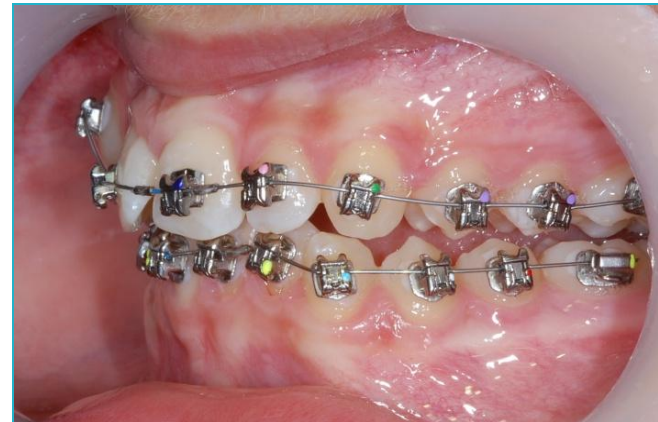

## Progress after 3 months



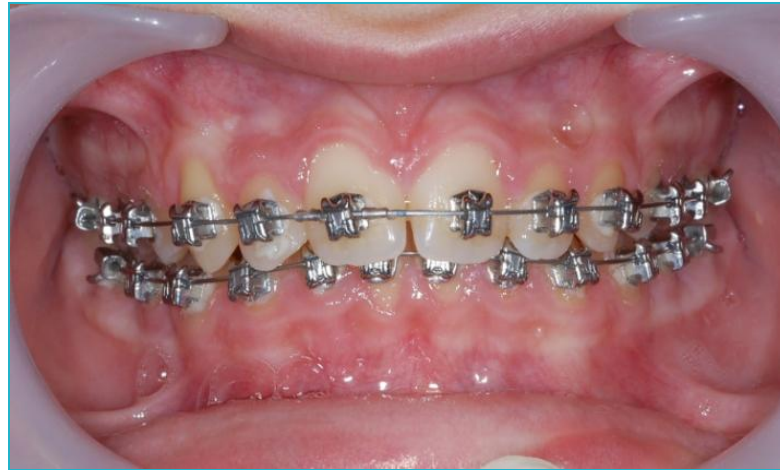

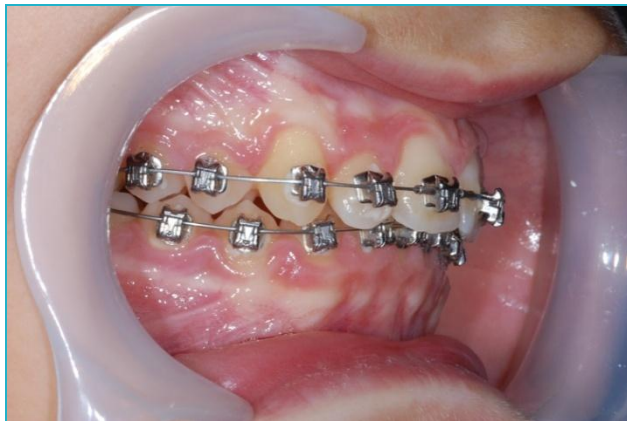

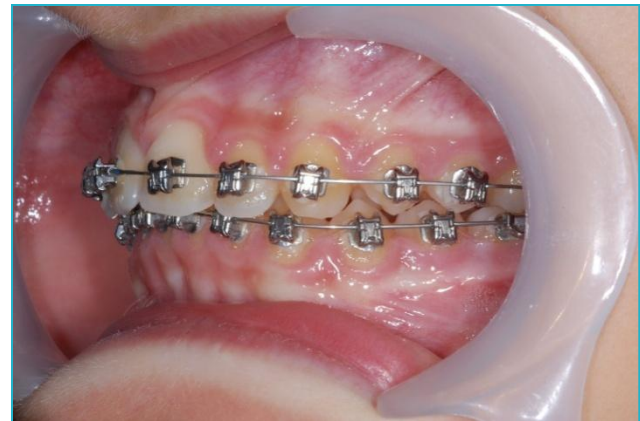

## Progress after 9 months



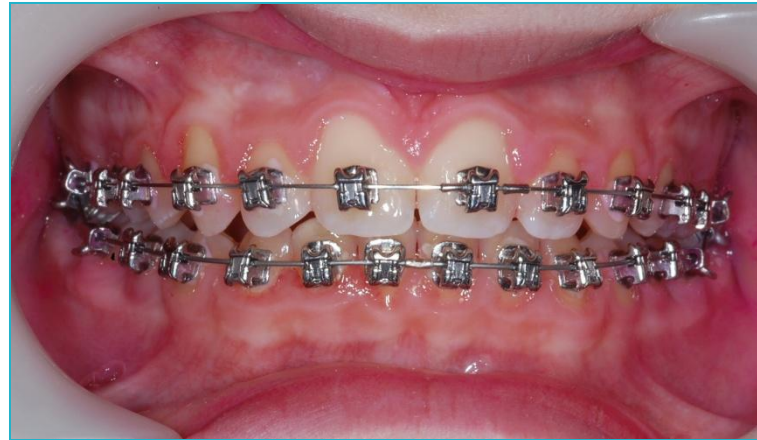

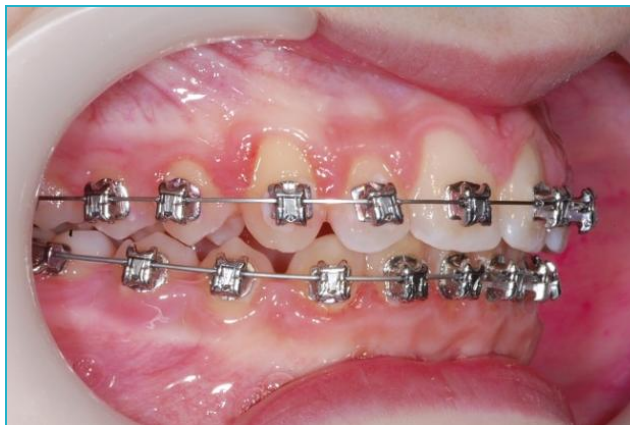

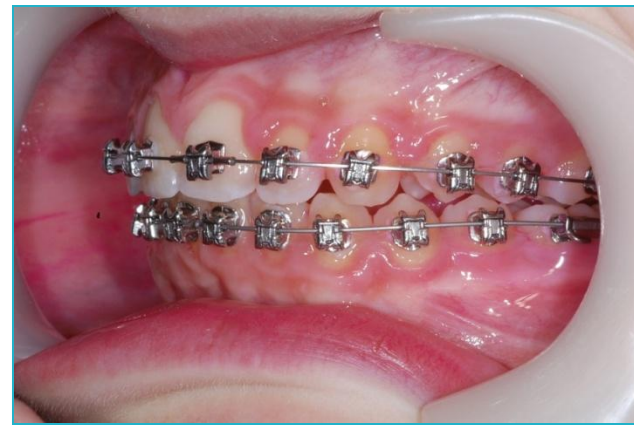

## Progress after 13 months



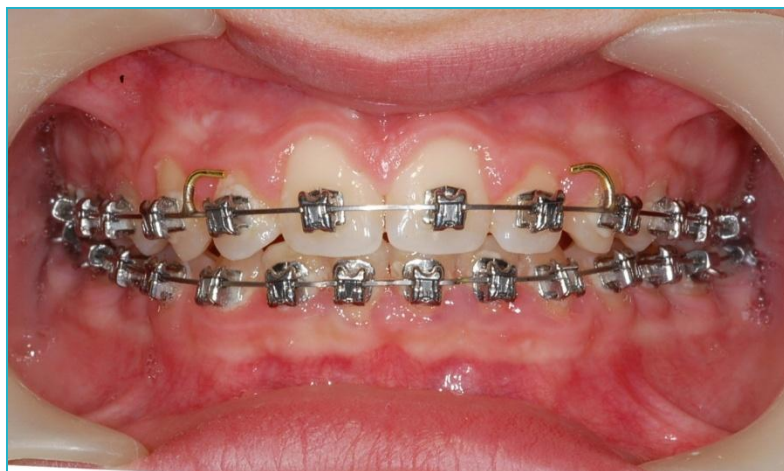

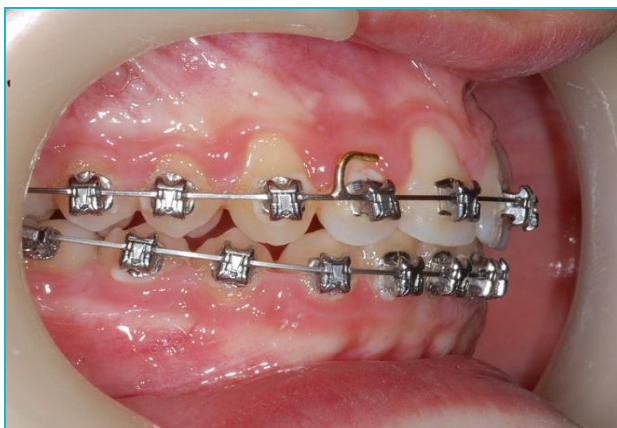

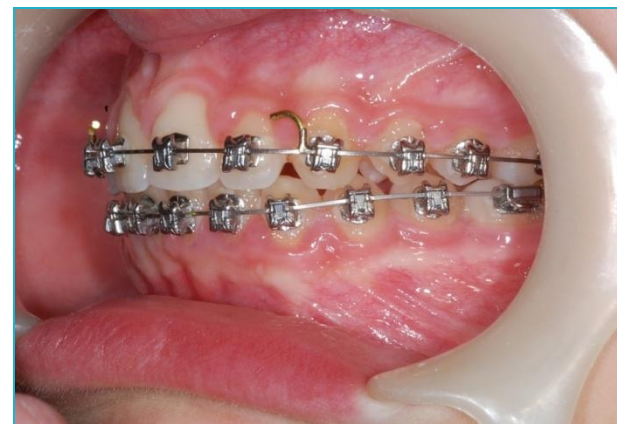

## Finished Result after 16 months



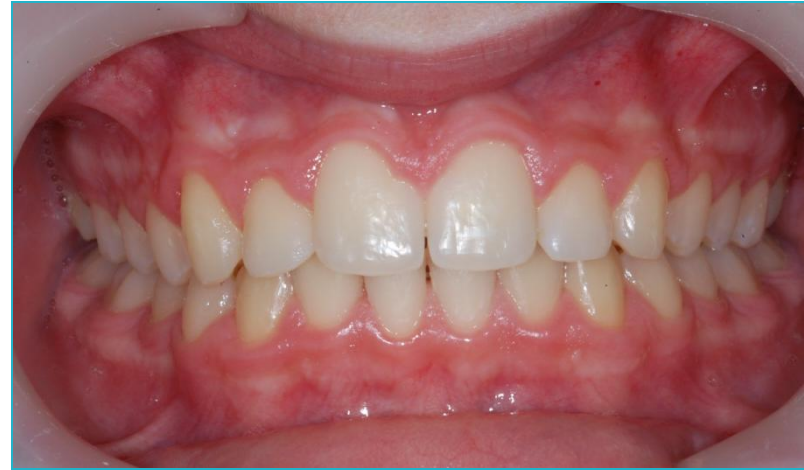

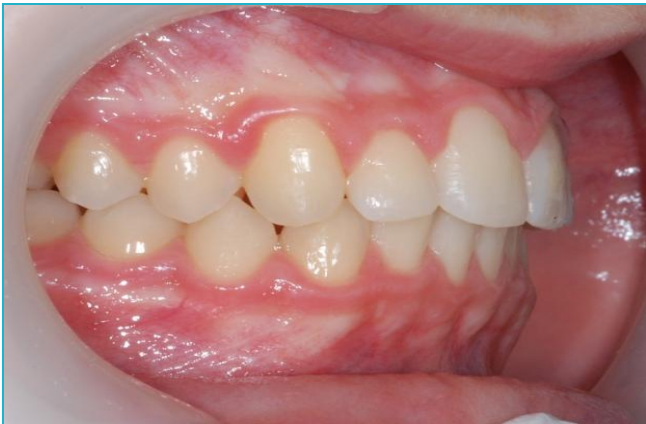

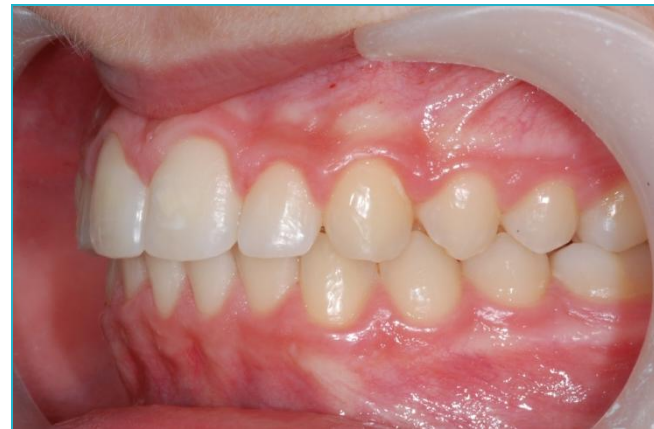

**Before**



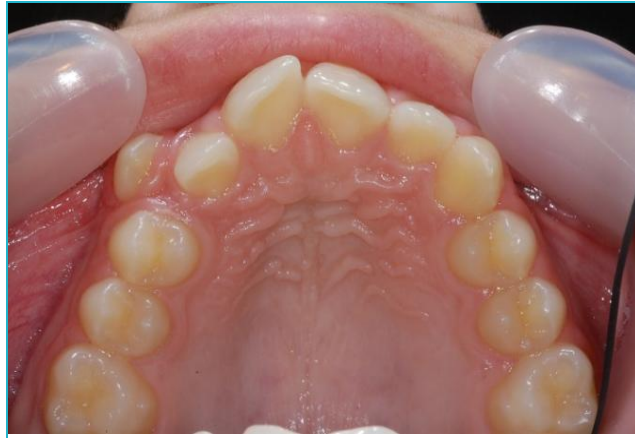

**After**



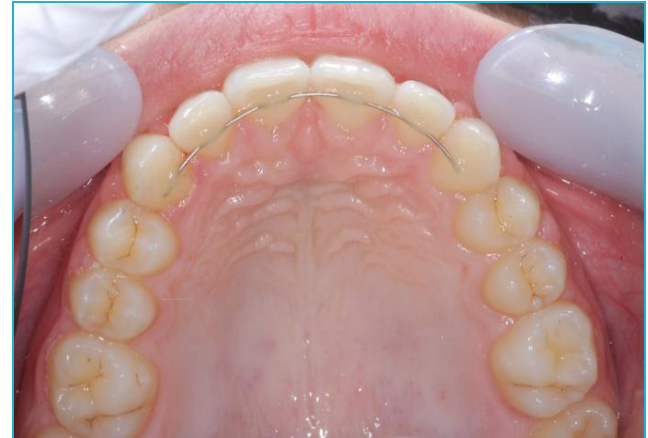

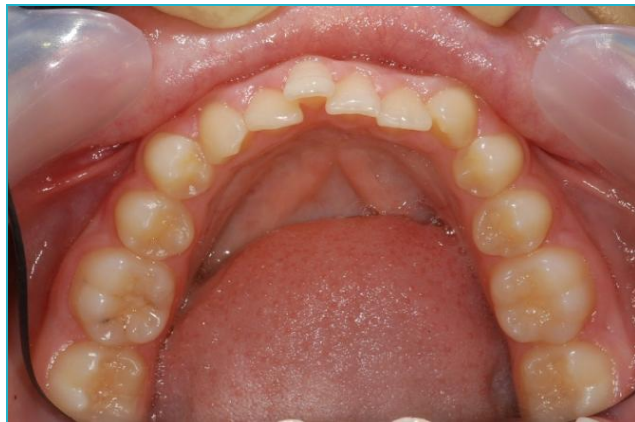

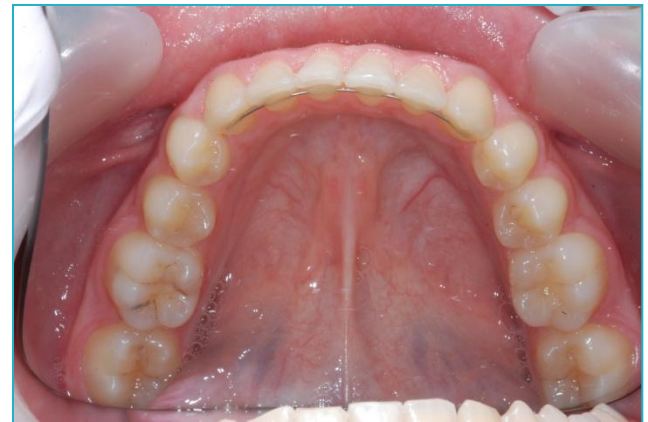

**Note the fixed retainers**



**Before**



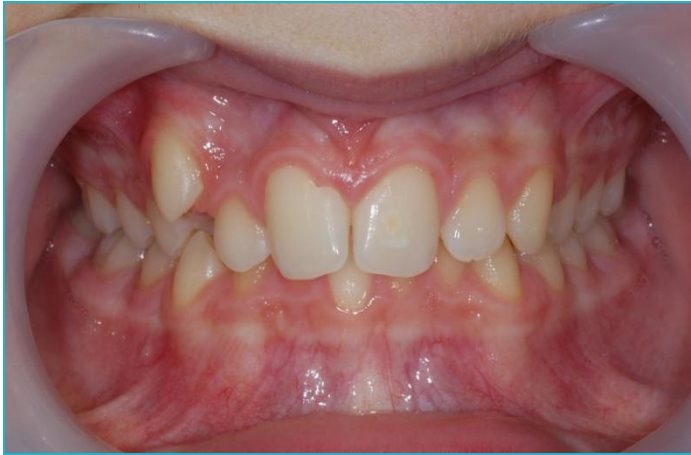

**After**



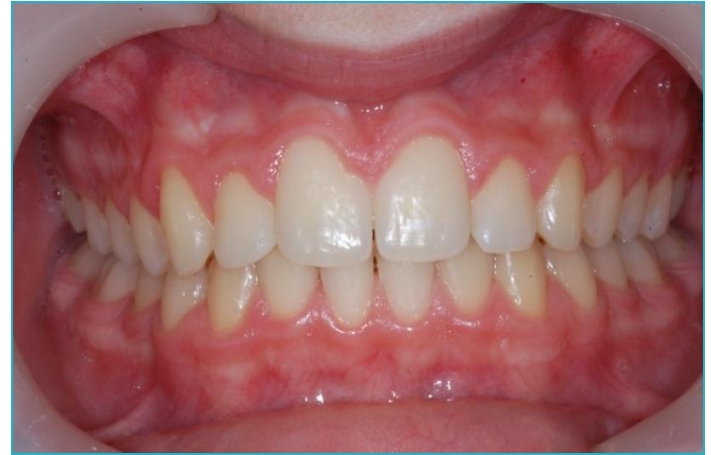

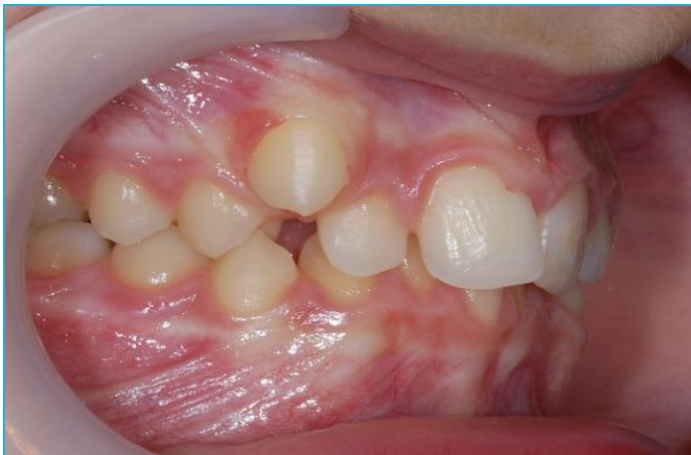

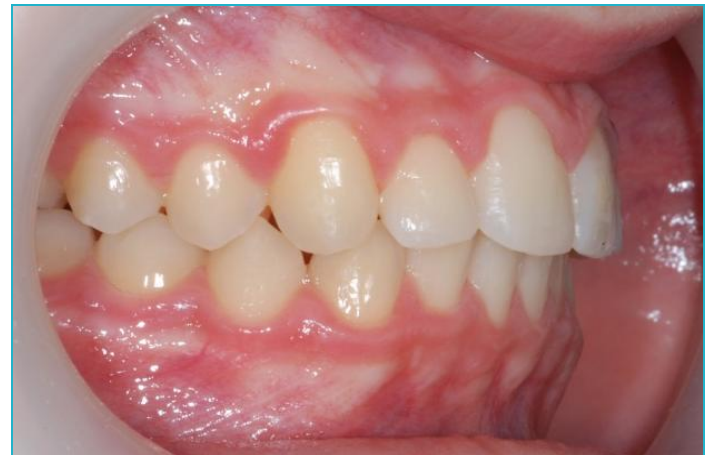

**16 months treatment, without extractions**

**Before**



**After**



## Upper arch sequence



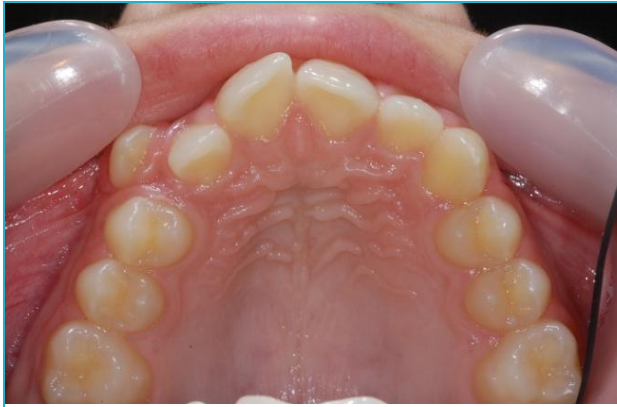

1



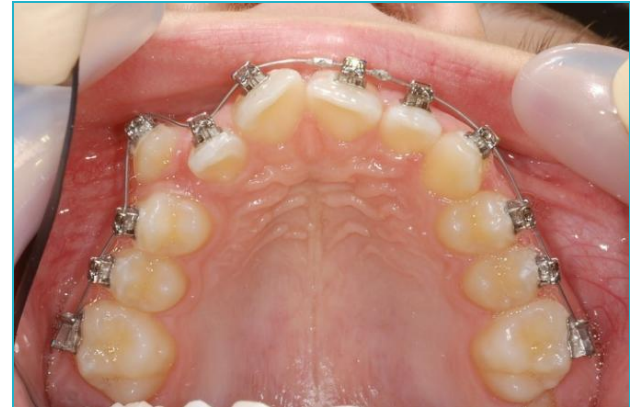

2



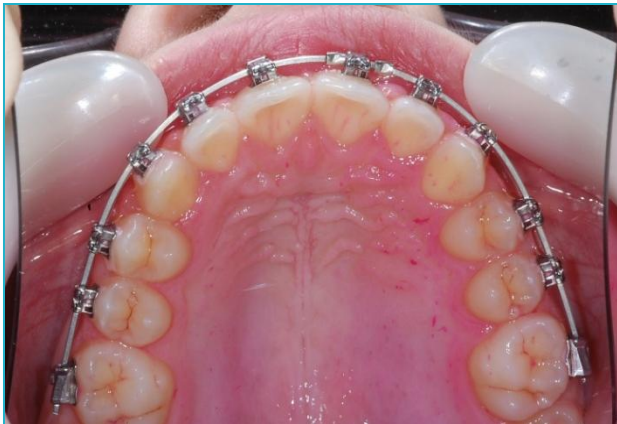

3



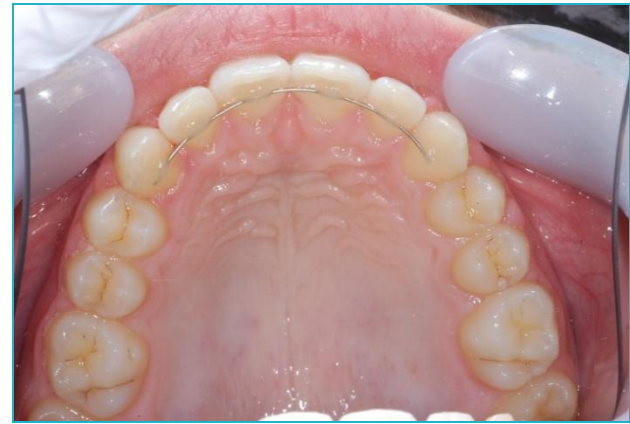

4

Smile Created by



*Confidence in your smile*