

At 11 years, Bethany was concerned about her crowded front teeth.



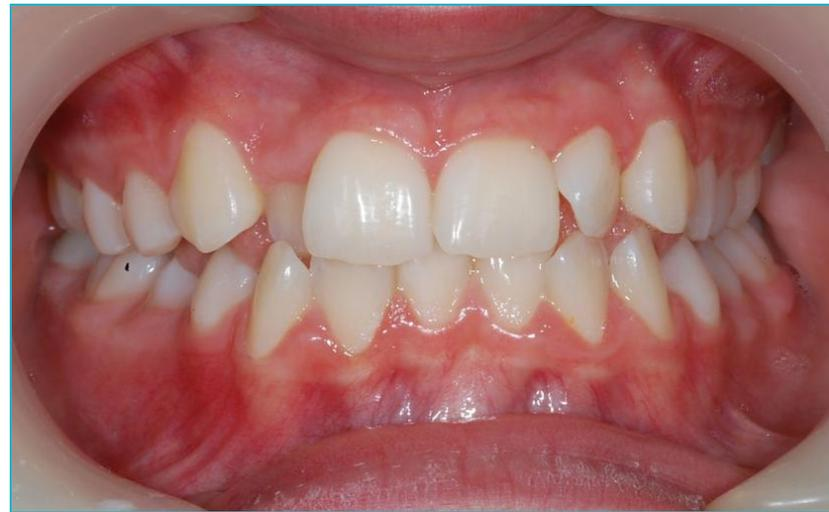

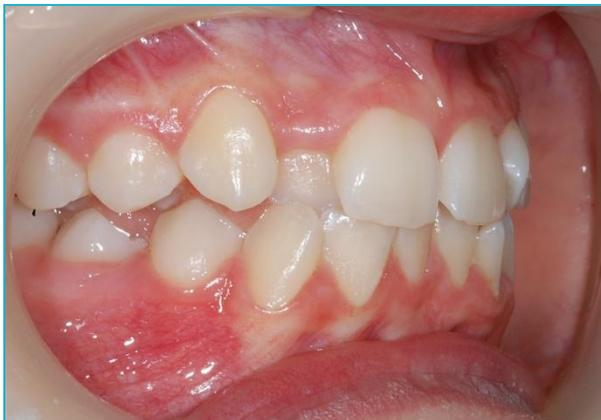

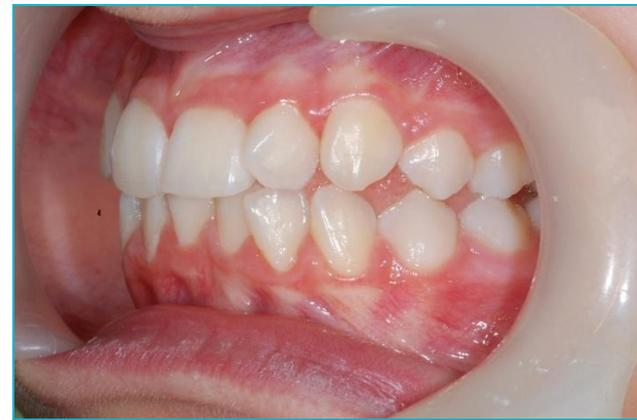

Dr Horobin used the Damon Q brace without extractions.



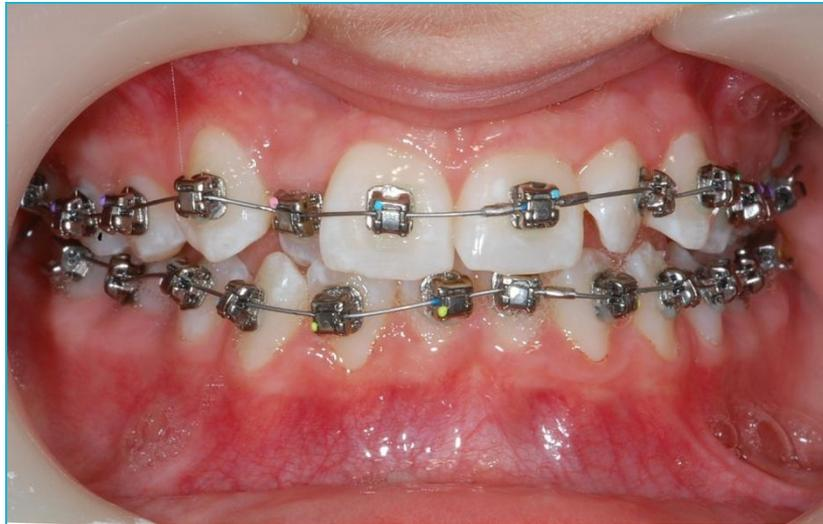

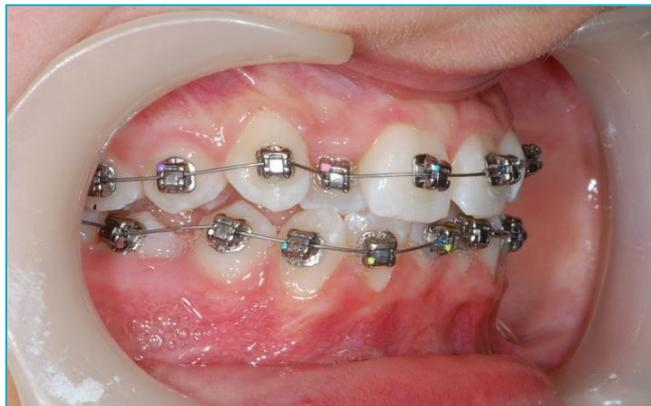

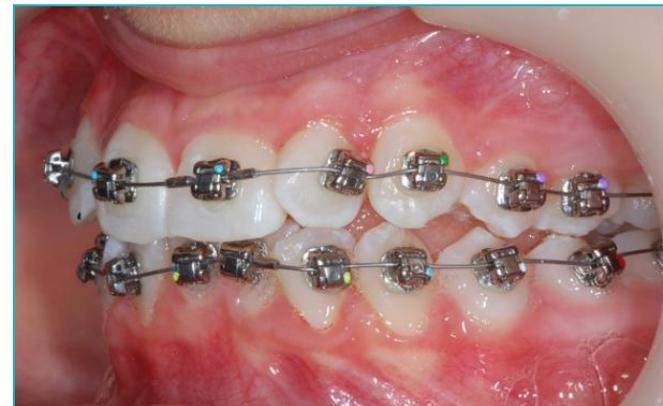

Progress after 2 months



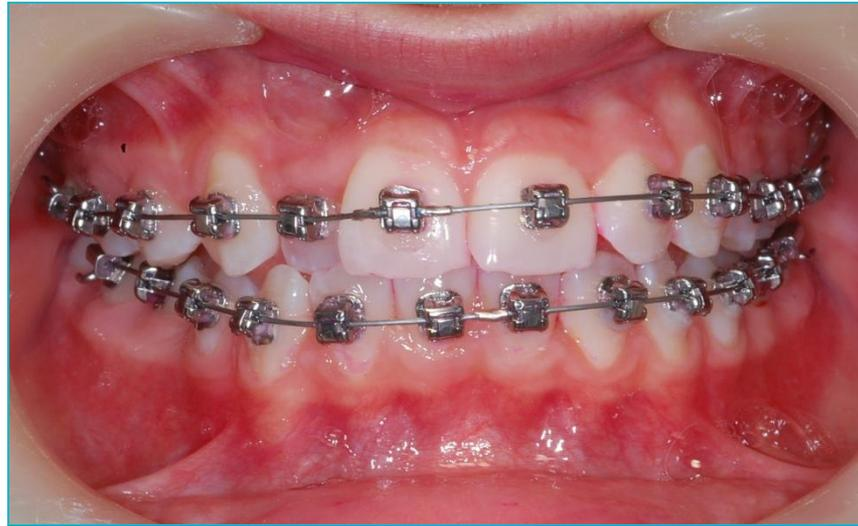

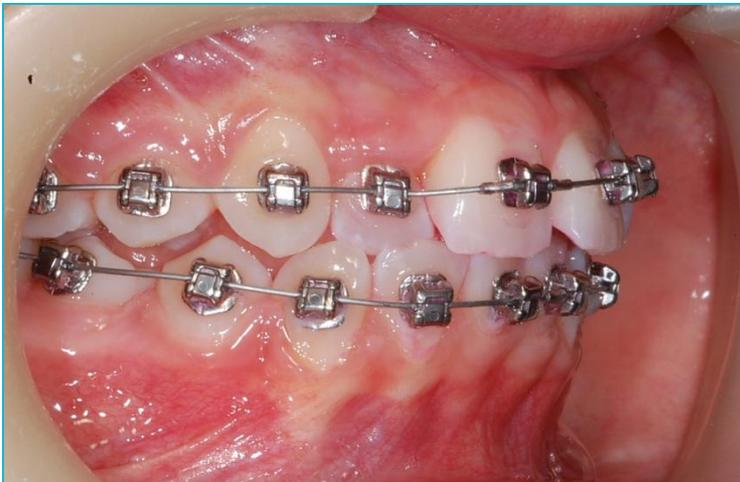

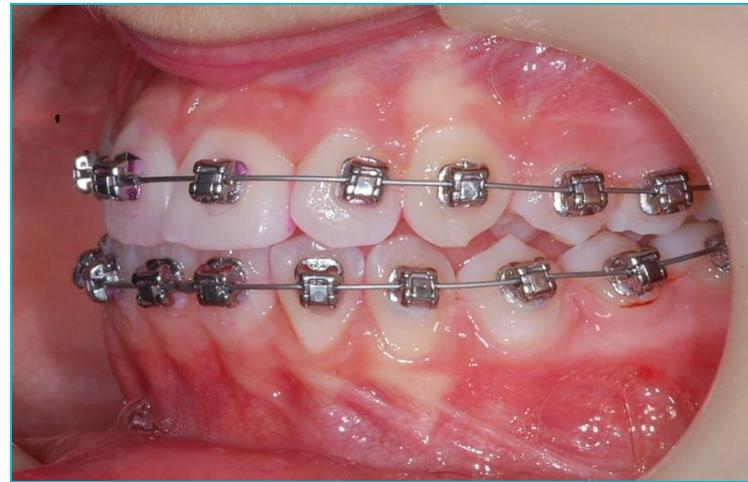

Progress after 3 months



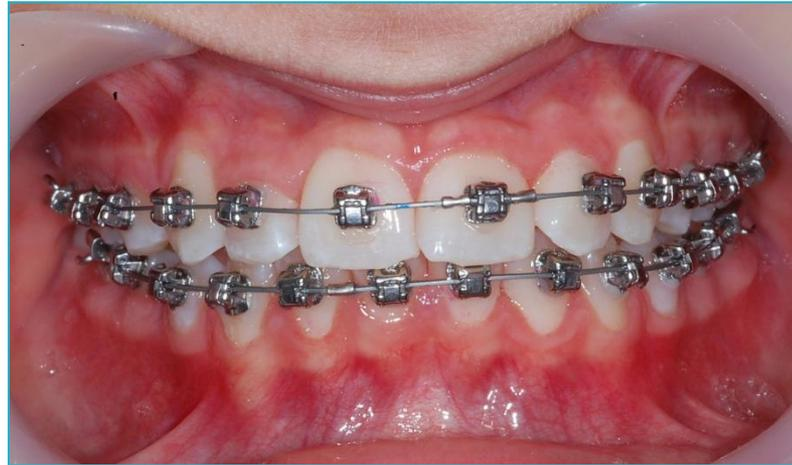

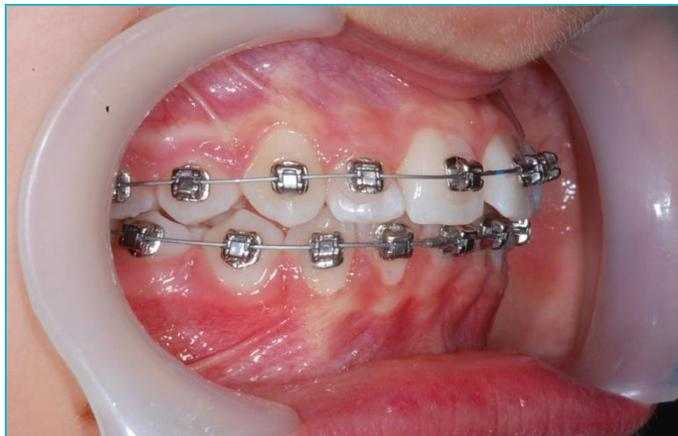

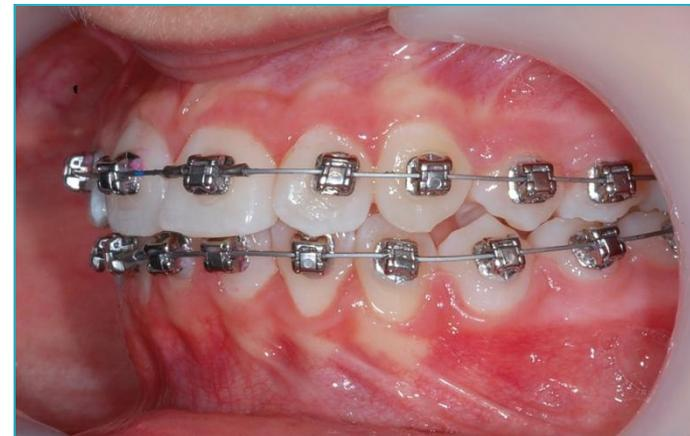

Progress after 7 months



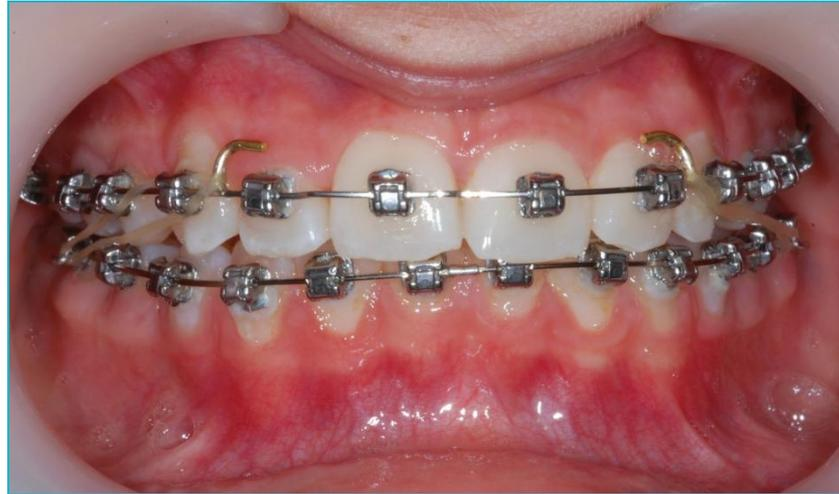

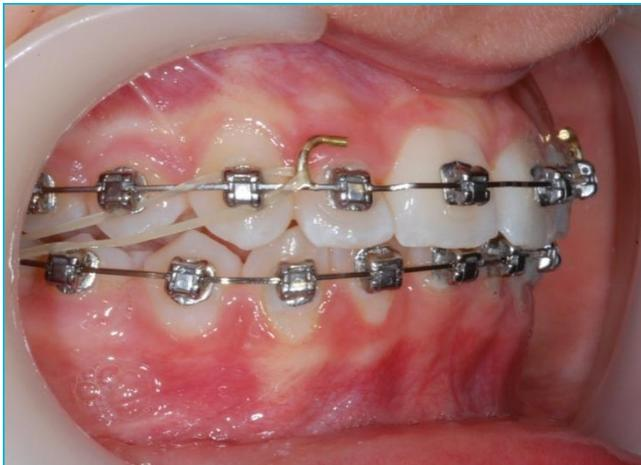

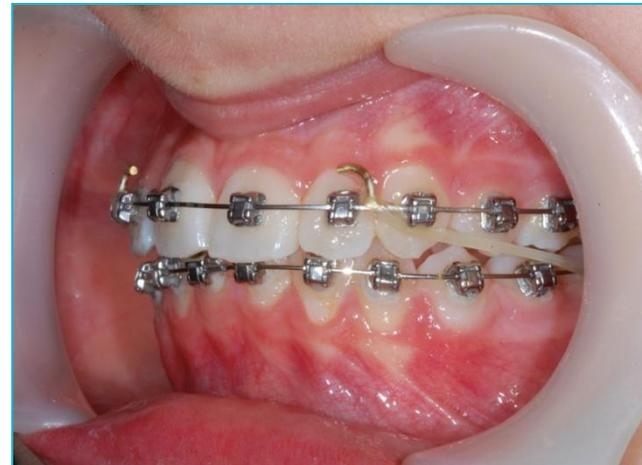

Finished Result after 8 months



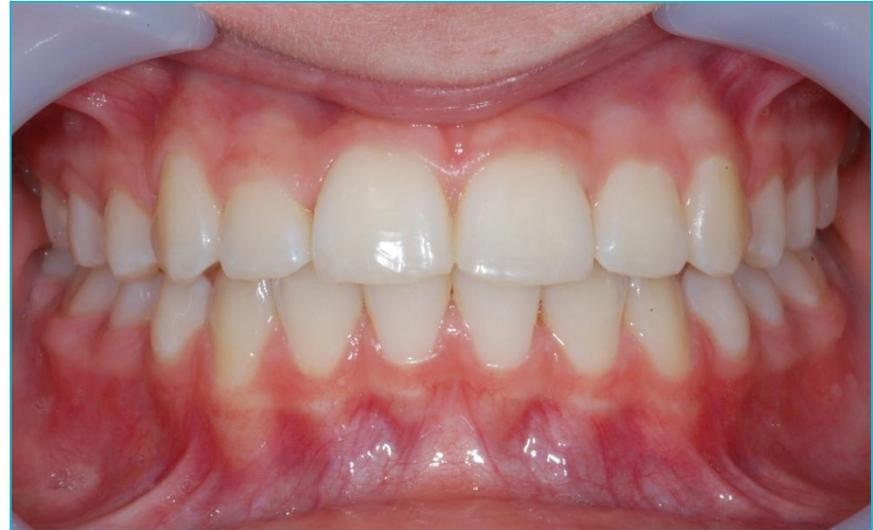

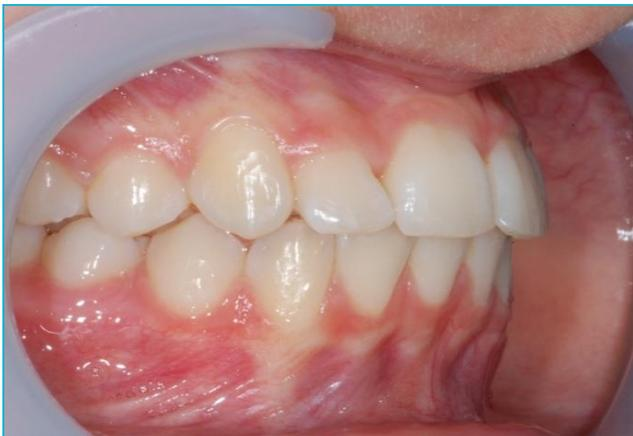

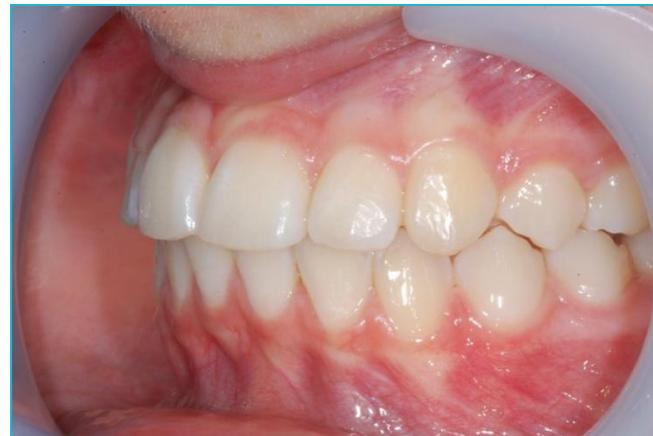

Before



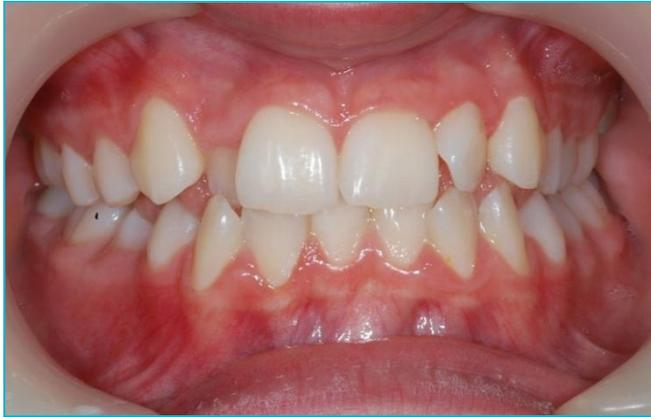

After



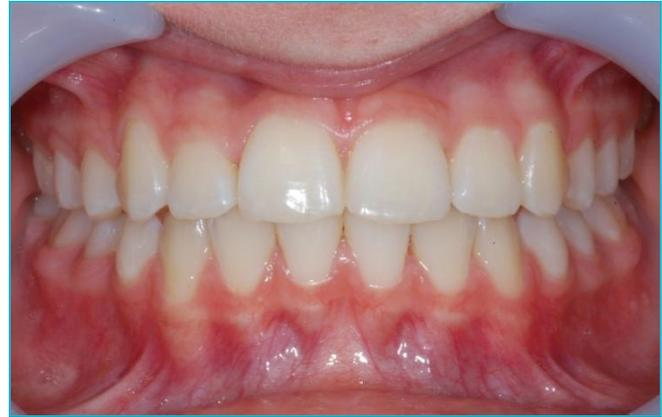

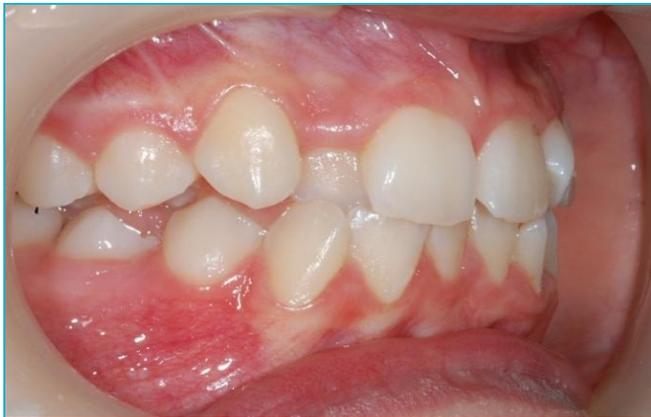

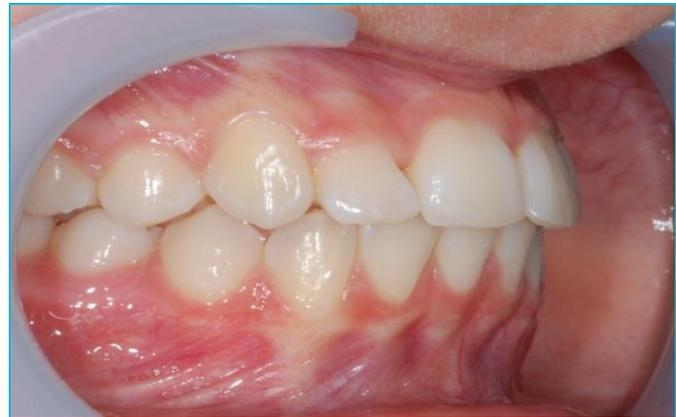

Before



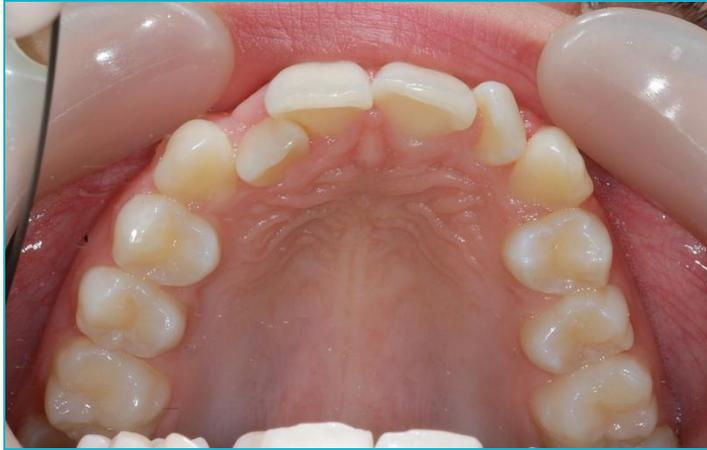

After



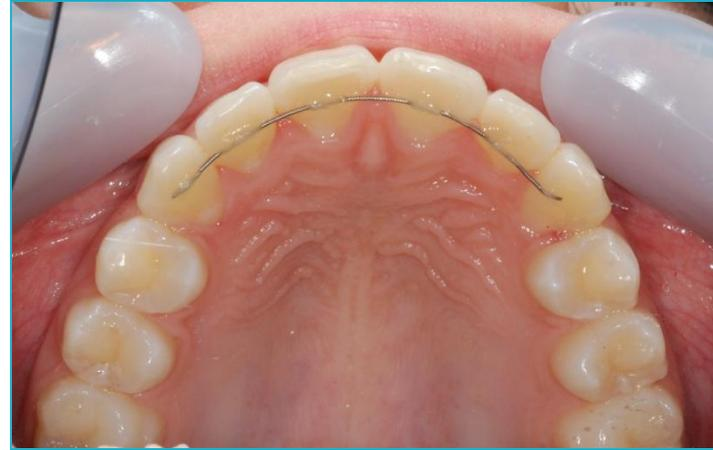

Note the fixed retainers



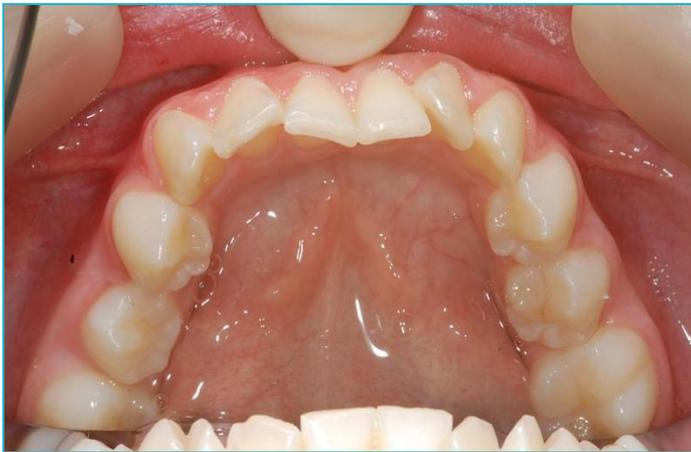

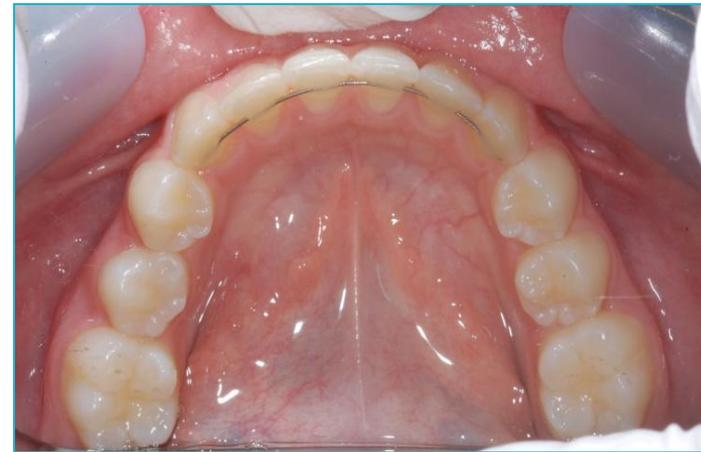

8 months treatment, without extractions

Before



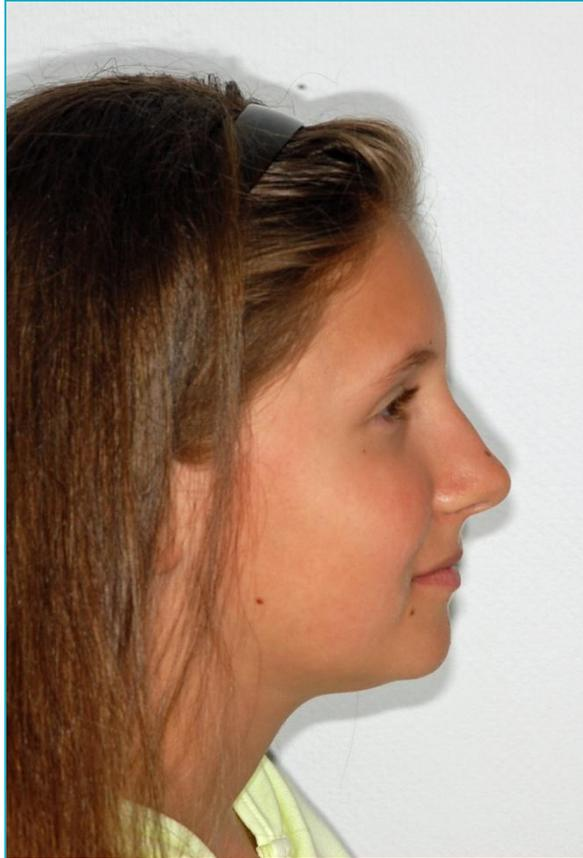

After



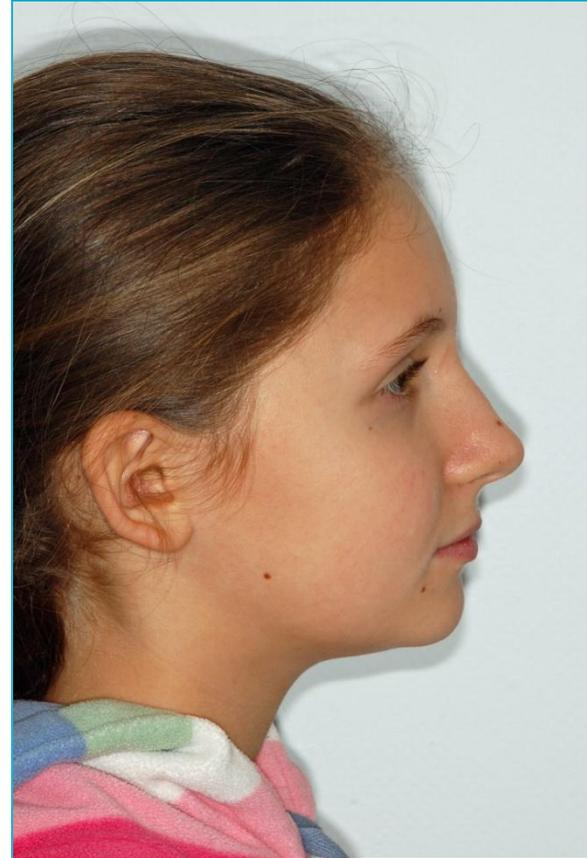

Facial Profile

Upper arch sequence



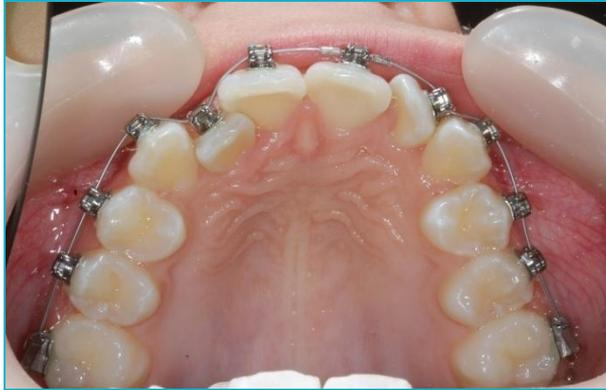

1



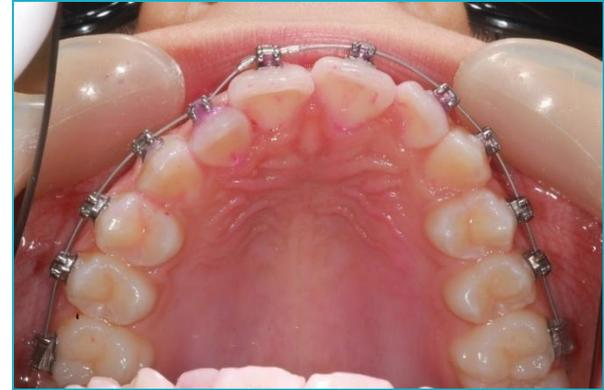

2



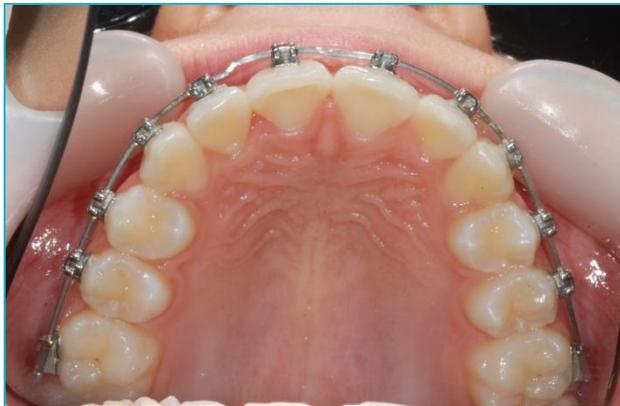

3



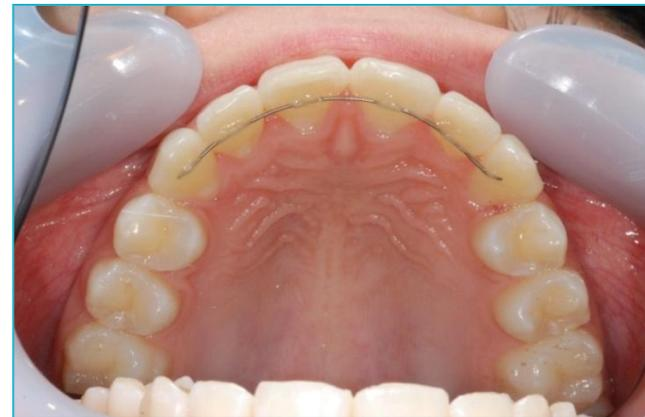

4

Before



After



Smile Created by



Confidence in your smile