

Damon Q

Emily presented at 13 years of age with an anterior open bite associated with thumb sucking

Treatment was complete after 6 months using the Damon Q system without extractions.



Emily



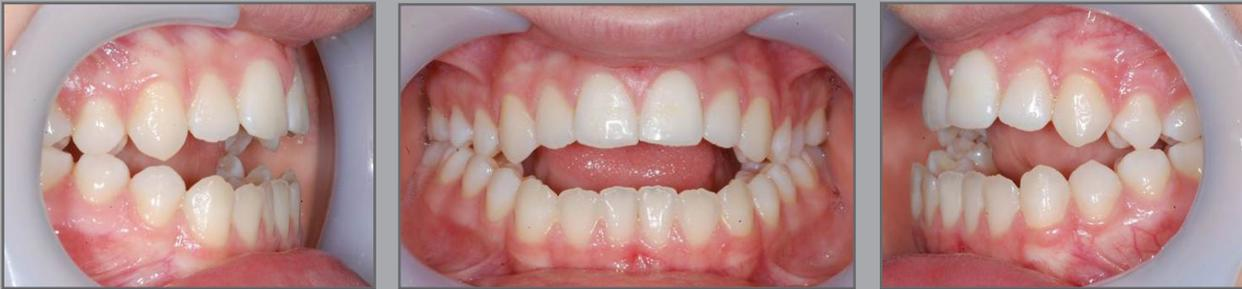

Dr Horobin used the Damon Q brace with anterior box elastics to close the bite.



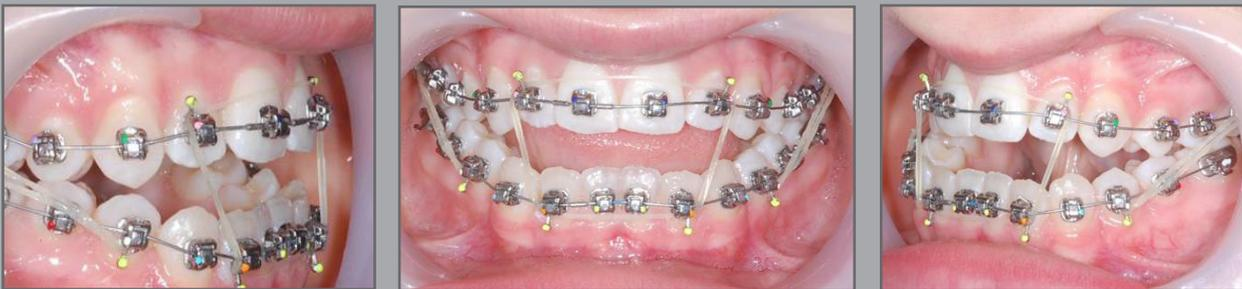

Progress after 2 months.



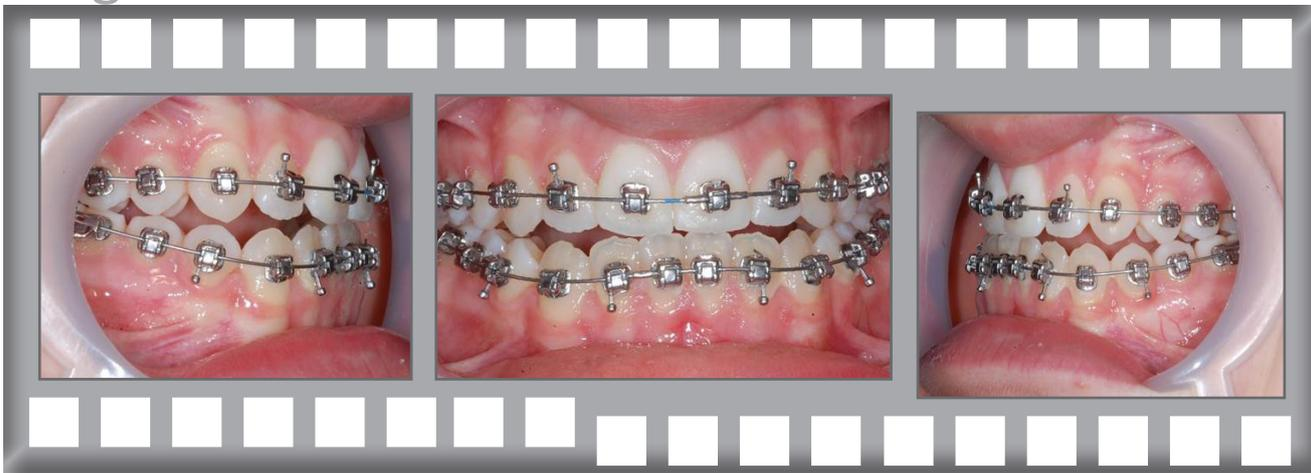

Progress after 3 months.



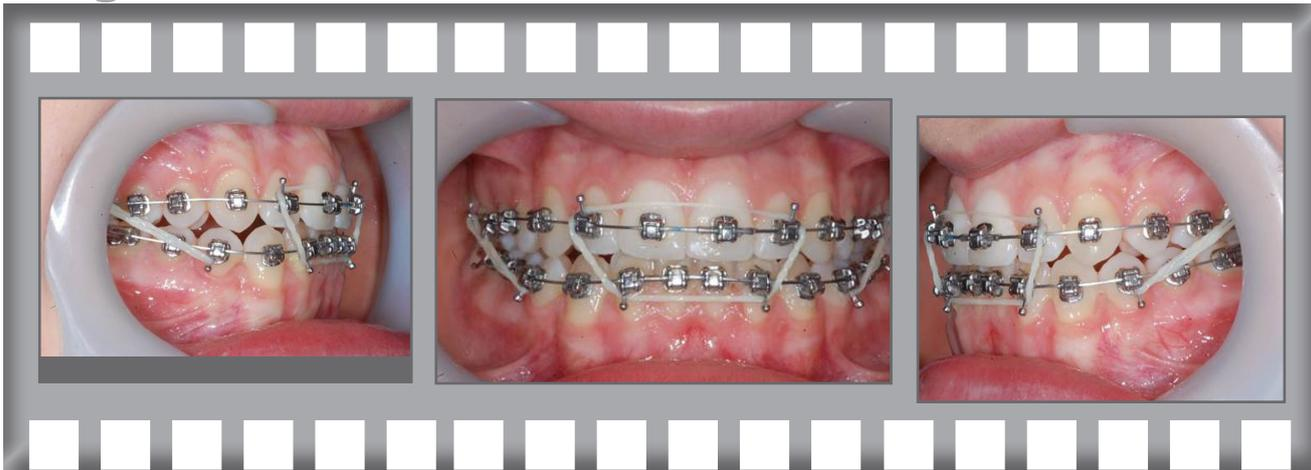

At debond an anterior elastic was provided to maintain the bite closure



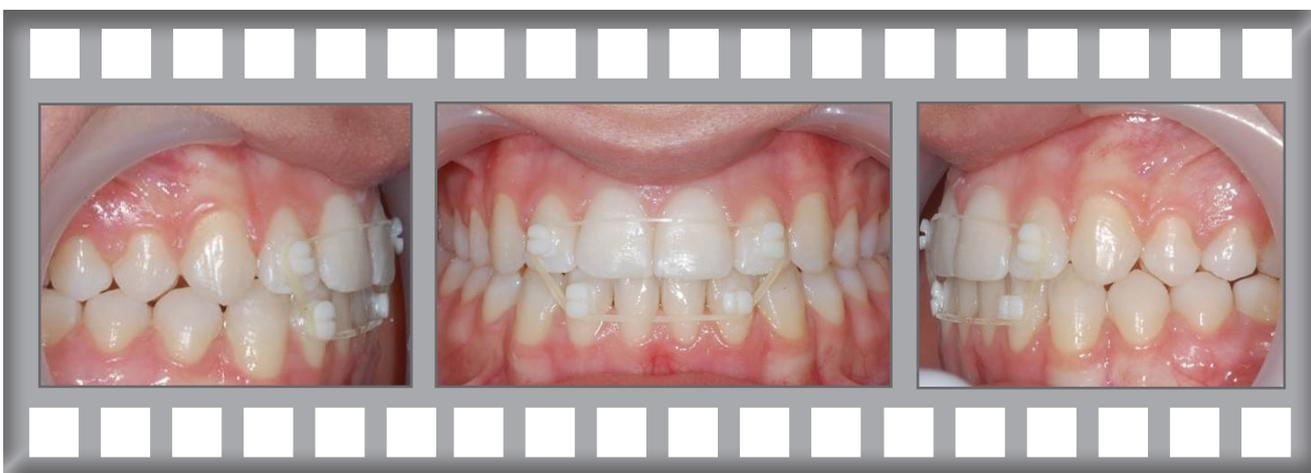

Finished result after 6 months.



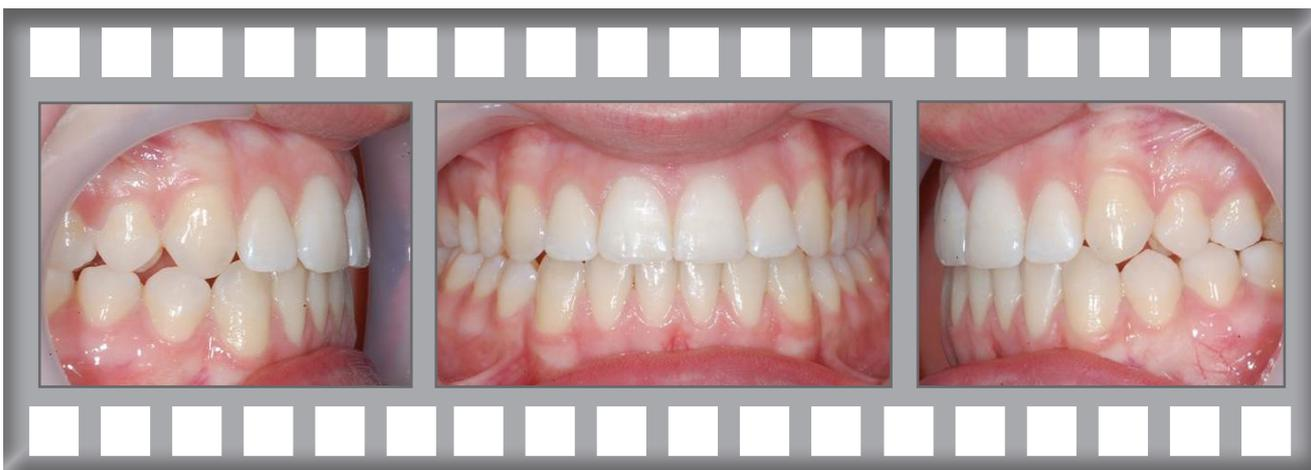

Damon Q Case History

Emily was delighted with her result.

Treatment was complete after 6 months using the Damon Q system without extractions.



After



Before

BEFORE



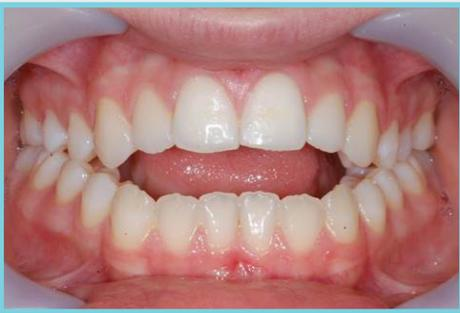

AFTER

