

Damon Clear

At 13 years, Toby was concerned about his crowded upper teeth.

Treatment was complete after 12 months using the Damon Clear system.



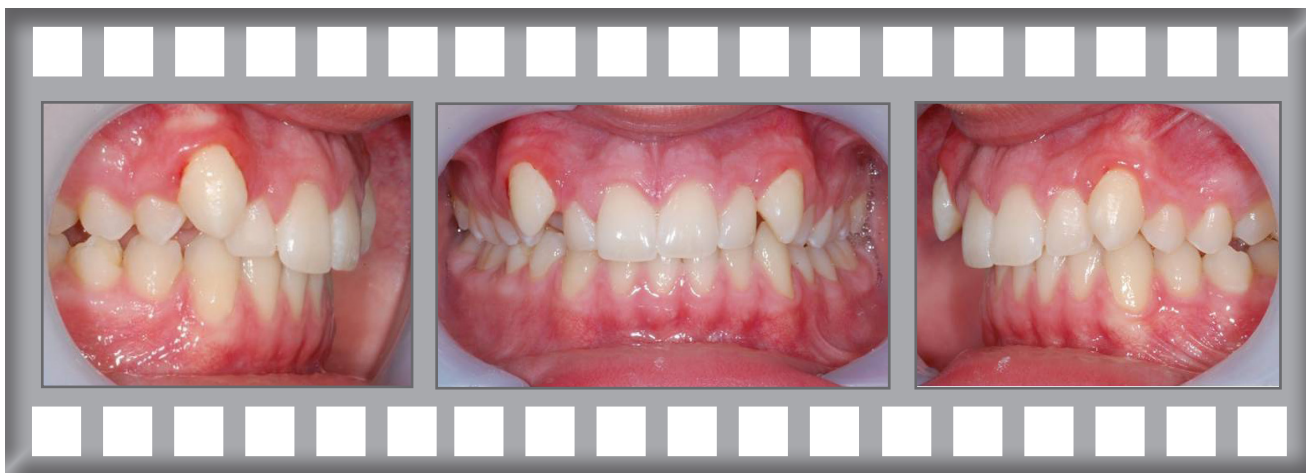

Dr Horobin used Damon Clear upper and lower fixed braces with no extractions.



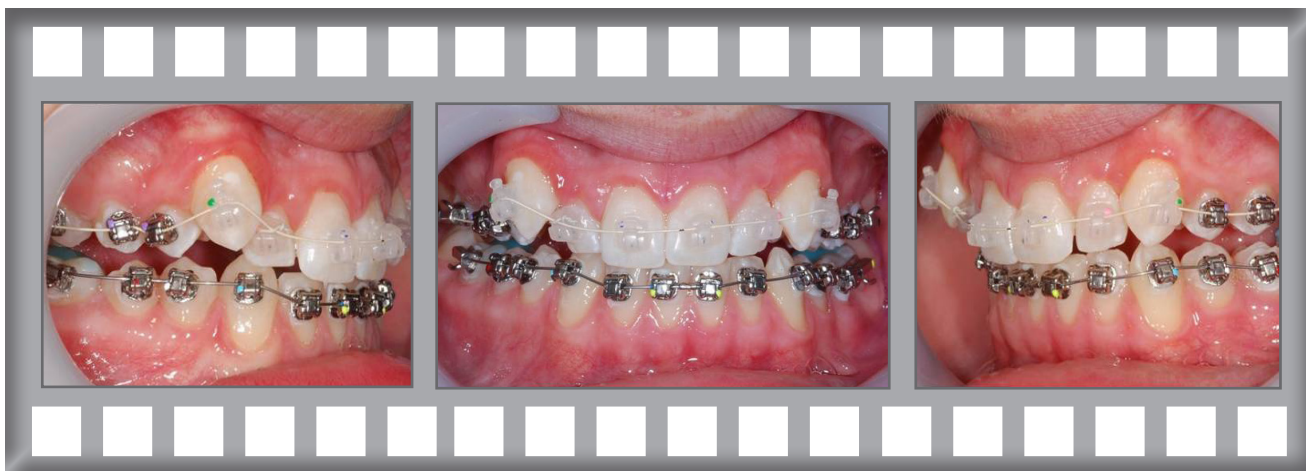

Progress after 3 months.



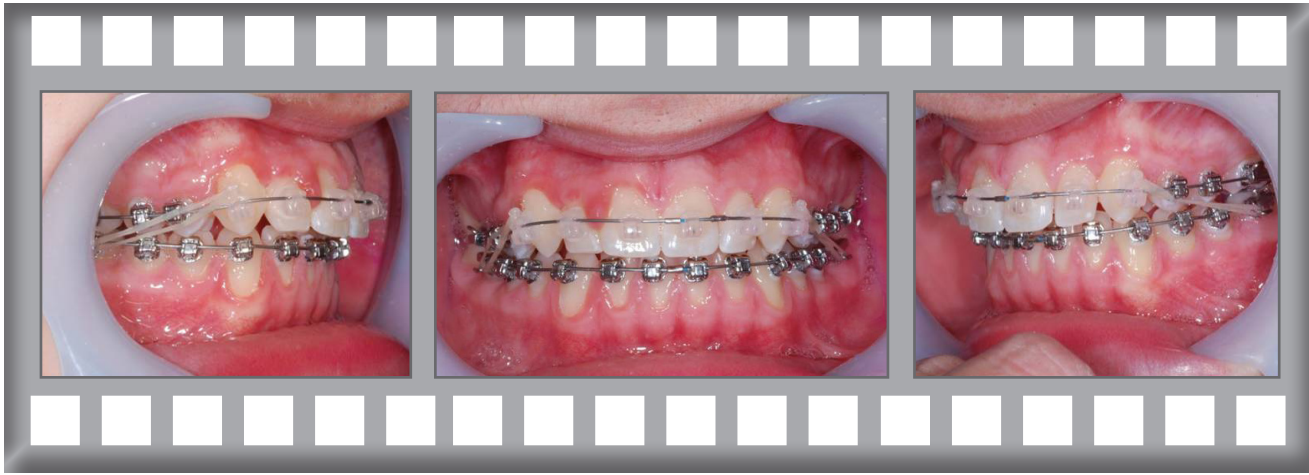

Progress after 6 months.



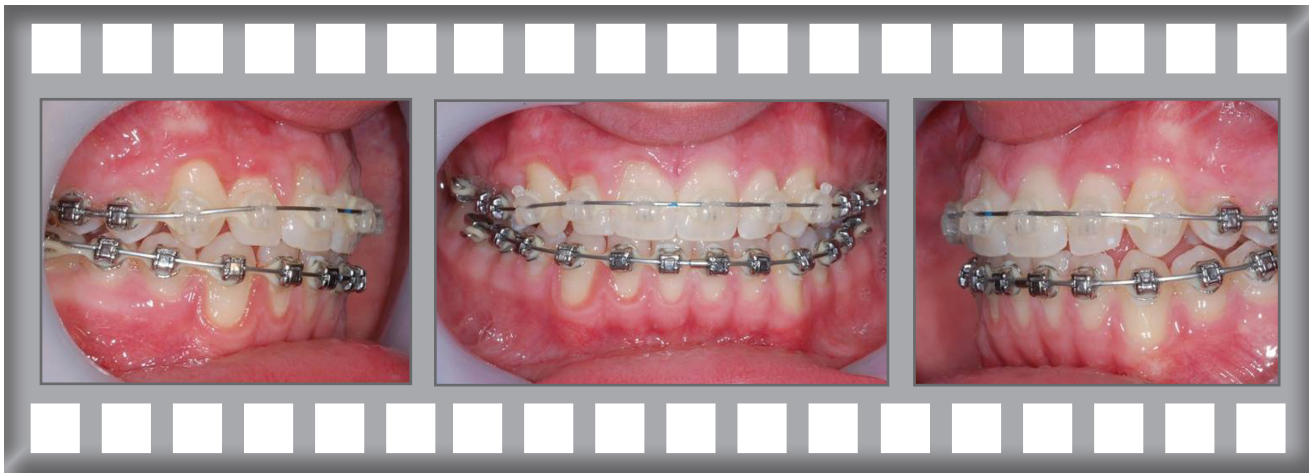

Progress after 12 months.





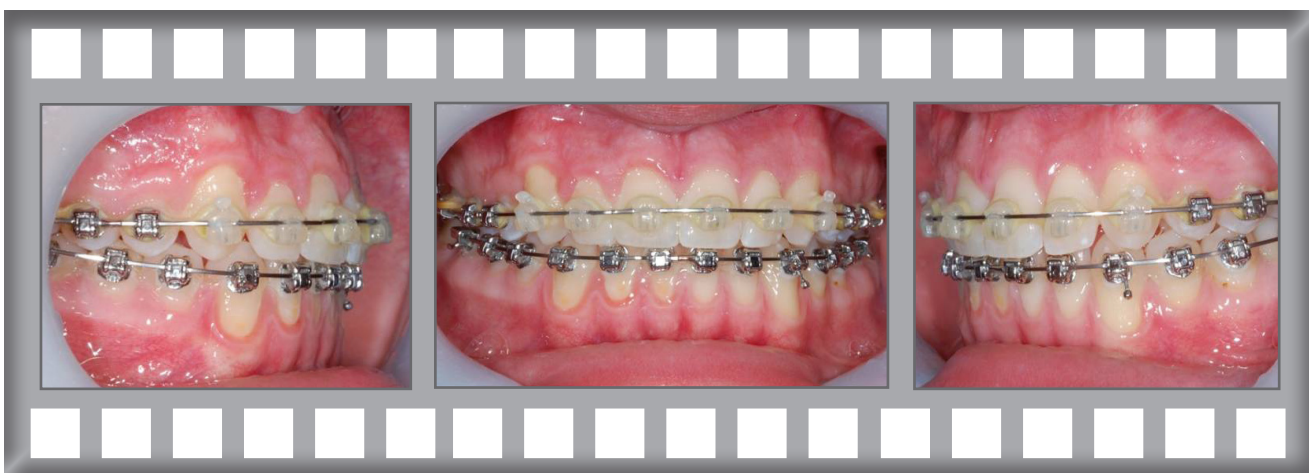

Toby was delighted with his result.

Treatment was complete after 12 months using the Damon Clear system without extractions.



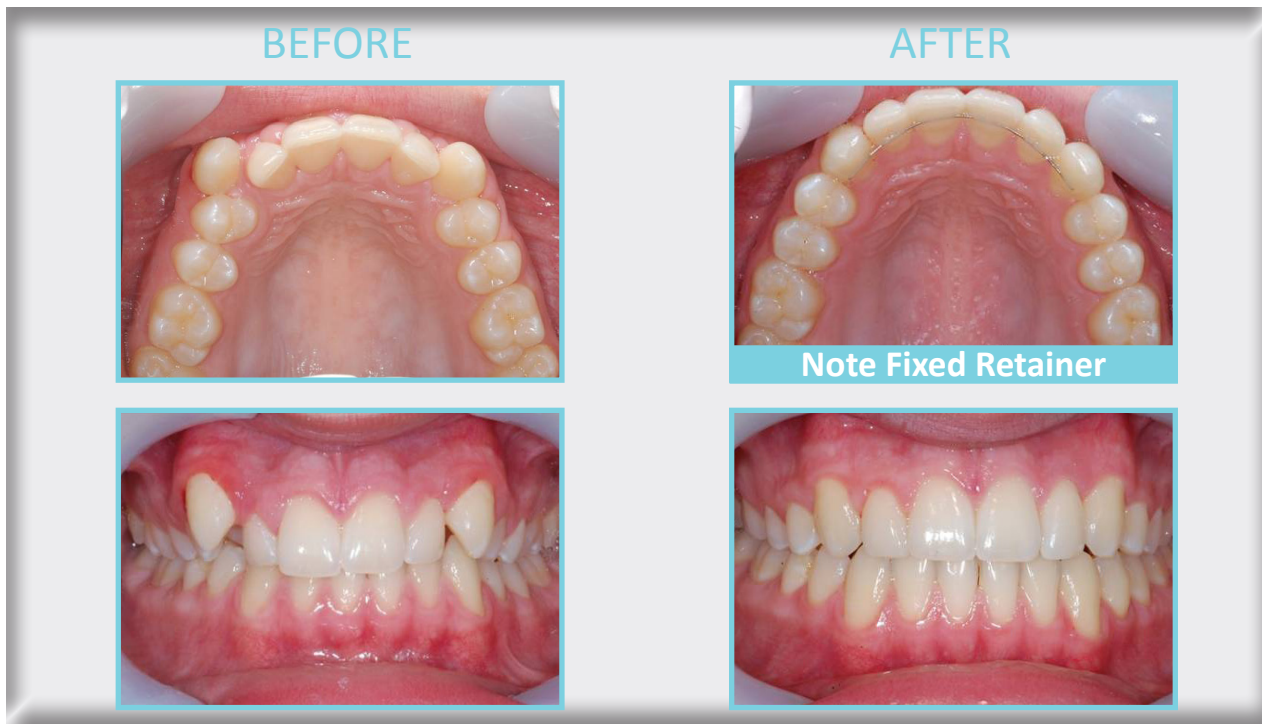

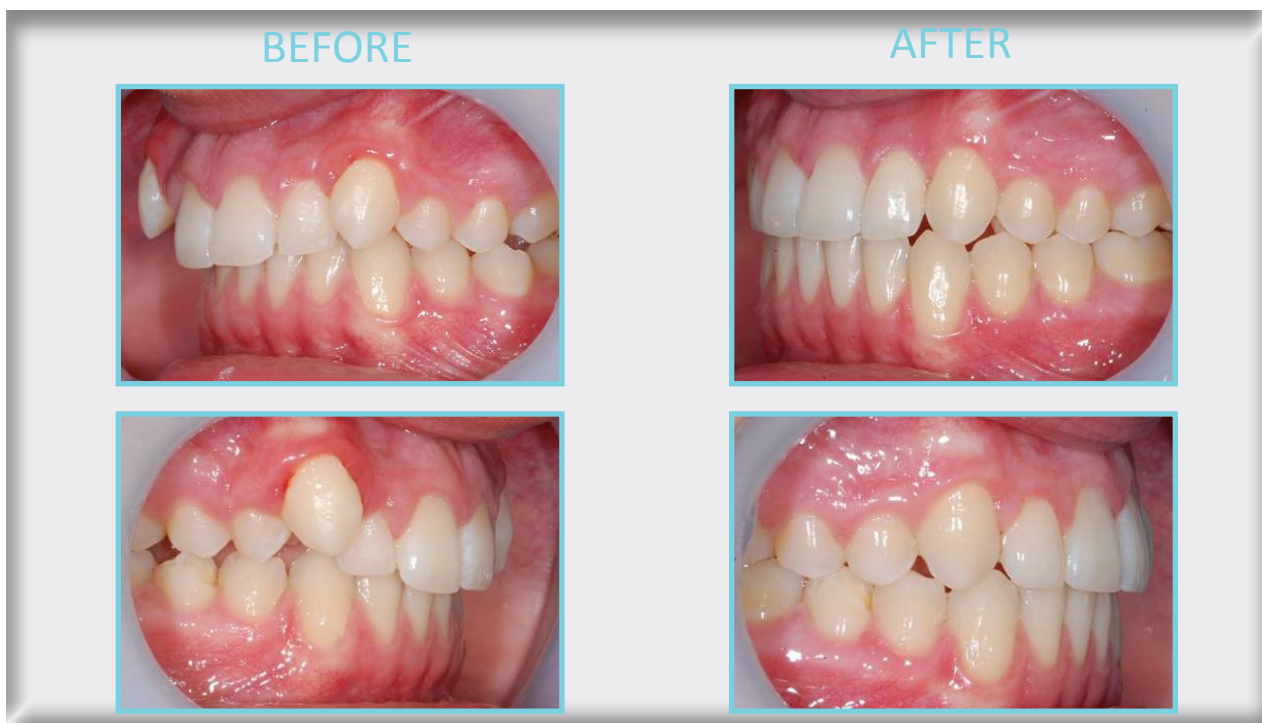

Damon Clear Case History