

Damon Clear

At 45 Jaqueline was concerned about her irregular teeth, especially the lowers.

Treatment was complete after 14 months using the Damon Clear system without extractions.



Jaqueline



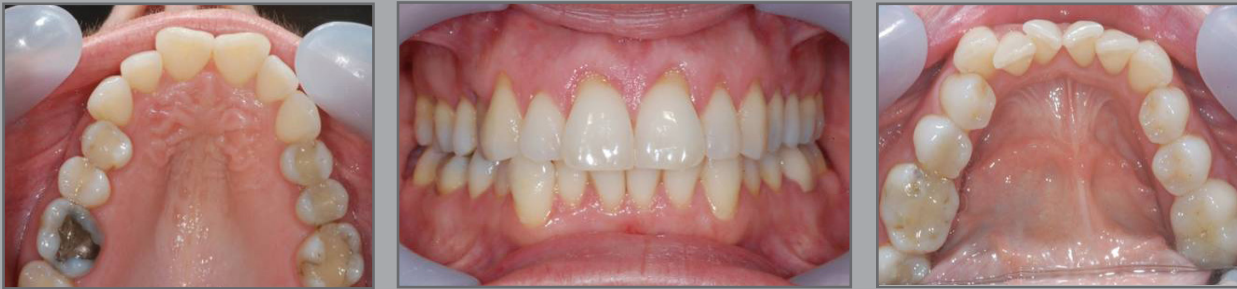

The lower teeth were very irregular and the uppers were slightly crowded.

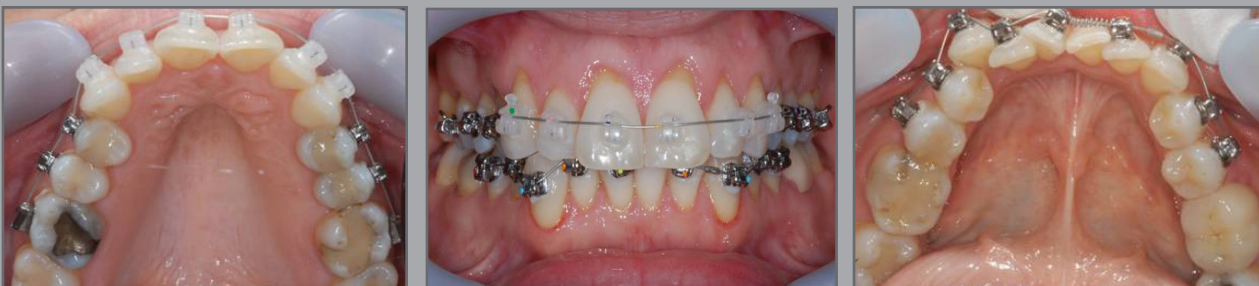

Dr Horobin used the Damon Clear system.

Progress after 4 months.



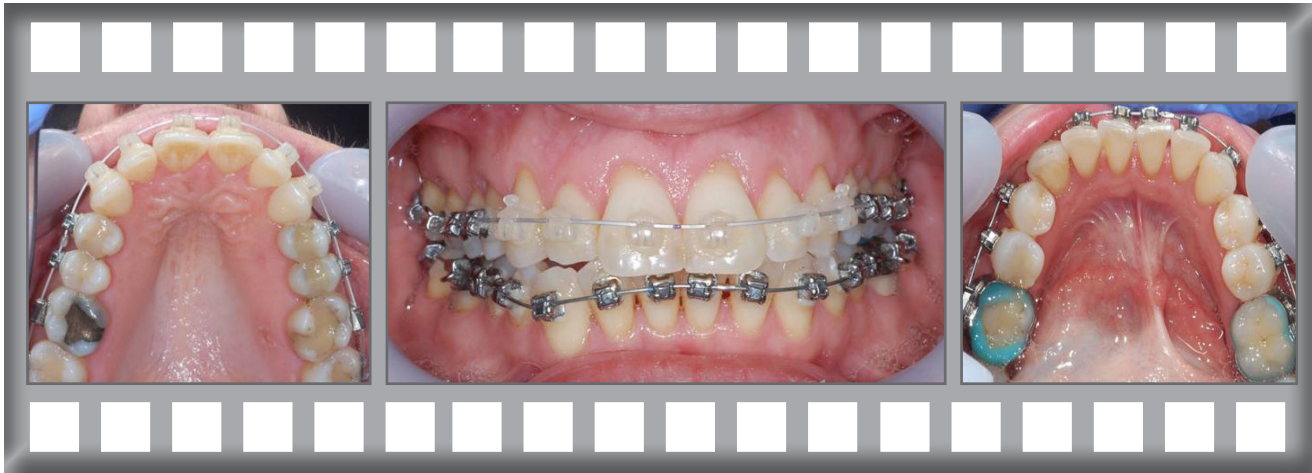

Progress after 9 months.



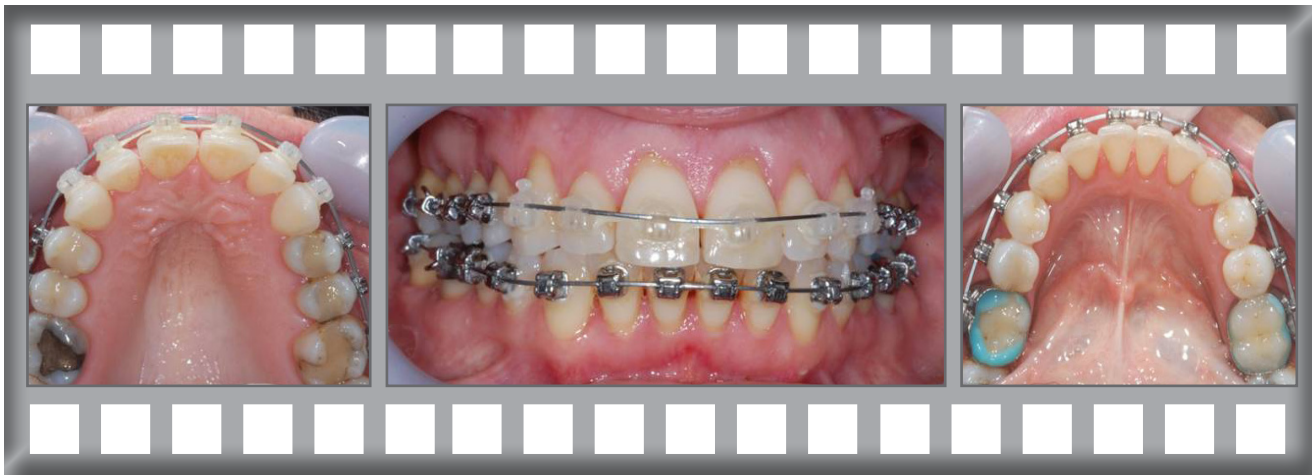

The finished result after just 14 months.





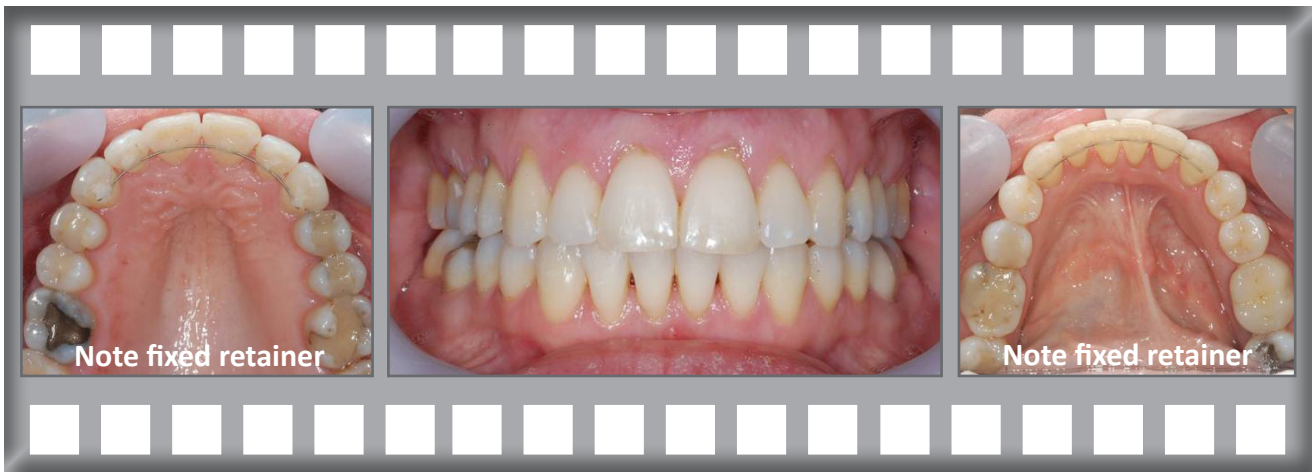

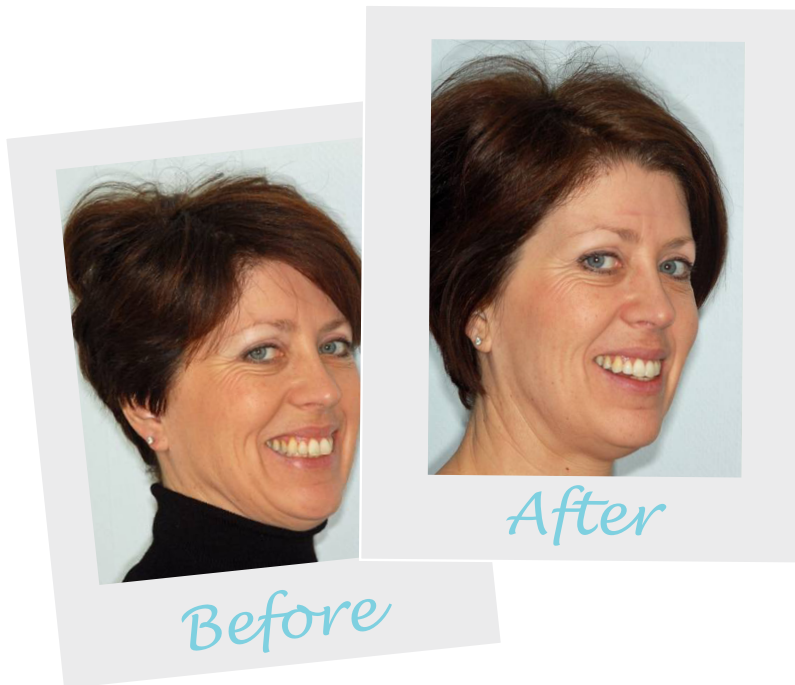

Jaqueline was delighted with her result.

Treatment was complete after 14 months using the Damon Clear system without extractions.

